

## Rare combination in an infant patient: trisomy 7p and tetralogy of Fallot

Osman Guvenc<sup>1</sup> , Murat Saygi<sup>1</sup>  and Tugba A. Duman<sup>2</sup> <sup>1</sup>Acibadem University, Medical Faculty, Department of Pediatric Cardiology, Istanbul, Turkey and <sup>2</sup>Haseki Training and Research Hospital, Department of Medical Genetics, Istanbul, Turkey

## Brief Report

**Cite this article:** Guvenc O, Saygi M, and Duman TA (2022) Rare combination in an infant patient: trisomy 7p and tetralogy of Fallot. *Cardiology in the Young* **32**: 2038–2040. doi: [10.1017/S1047951122001044](https://doi.org/10.1017/S1047951122001044)

Received: 3 February 2022  
Accepted: 9 March 2022  
First published online: 12 April 2022

**Keywords:**

Trisomy 7p; Tetralogy of Fallot; Infant

**Author for correspondence:**

Osman GÜVENÇ, M.D., Merkez Halkalı Mahallesi, Turgut Özal Bulvarı, No:16, Küçükçekmece İstanbul, Turkey. Tel: 0505 5013646 7 02124044444-4286.  
E-mail: [osmanguvenc1977@gmail.com](mailto:osmanguvenc1977@gmail.com)

**Abstract**

This case report presents an infant patient with the association of trisomy 7p and tetralogy of Fallot (ToF). Patients diagnosed with trisomy 7p should certainly be scheduled for an echocardiographic exam and be scanned for any CHD that may accompany it. The CHD that most frequently accompany this syndrome include atrial septal defect, ventricular septal defect, and patent ductus arteriosus. Yet, it should be known that ToF may also be present, albeit rarely.

Trisomy 7p is a rarely seen genetic abnormality. Very few patients have been reported in the literature. The clinical signs associated with this abnormality have been clearly defined.<sup>1</sup> These include psychomotor retardation, a wide and protruding forehead, posterior fontanelle remaining open, hypertelorism, low-set ear, abnormal palmar lines, ocular, genital, and cardiovascular abnormalities.<sup>1,2</sup> Changes in the number of copies such as chromosomal duplications or deletions may be associated with cardiovascular abnormalities.<sup>2</sup> Various cardiovascular abnormalities may be seen in more than one-third of trisomy 7p patients.<sup>3</sup>

Tetralogy of Fallot (ToF) is the most frequently observed cyanotic CHD, and its incidence is 0.34 per 1000 live births. Patients present with a wide perimembranous ventricular septal defect, overriding of the aorta, stenosis in the right ventricular outflow, and right ventricular hypertrophy.<sup>4</sup> The disease is also accompanied by various genetic or chromosomal syndromes in approximately 15% of patients.<sup>5</sup> In this case report, we present an infant patient with a combination of partial trisomy 7p and ToF.

**Case report**

The female infant delivered through normal spontaneous vaginal birth by a 34-year-old healthy mother at week 36 as G4D2Y2 had a birth weight of 1940 g, which was small for her gestational age, and an APGAR of 6/7. The mother's antenatal history did not include smoking, alcohol, warfarin, or another drug use or any other chronic conditions. The patient, who had facial dysmorphism and whose parents were first cousins, underwent abdominal ultrasonography, and the result was normal. ToF was identified during echocardiographic exam (Fig 1). The brain magnetic resonance showed that both occipital lobes were hypoplastic, ectasia was present in the ventricular system, and there was widening of the peripheral cerebrospinal fluid distance in the frontotemporal anterior parts. The patient was identified to have severe sensorineural hearing loss during the hearing test. She was scheduled for chromosome analysis.

The chromosome analysis performed on the short-term lymphocyte culture derived from peripheral blood yielded the result of der(15)t(7;15)(p10;q10). On the meta-phases derived from the patient's materials, trisomy of the p arm of the chromosome number 7 was identified (Fig 2).



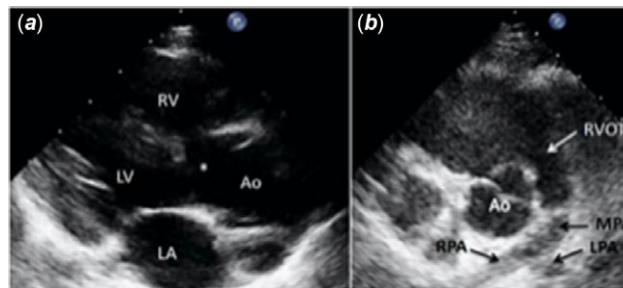

**Figure 1.** In echocardiographic examination; (a) Dextroposition of the aorta and large perimembranous ventricular septal defect (star) are observed. (b) Normal relationship between the aorta and pulmonary artery and RVOT are seen. It is seen that the pulmonary annulus and main pulmonary artery are hypoplastic, and the branches of the pulmonary artery are well developed and confluent. **RV:** Right ventricle, **LV:** Left ventricle, **Ao:** Aorta, **LA:** Left atrium, **RVOT:** Right ventricular outflow tract, **MPA:** Main pulmonary artery, **LPA:** Left pulmonary artery, **RPA:** Right pulmonary artery.



**Figure 2.** The karyotype image of the case.

The parents underwent chromosome analysis. While the mother had normal karyotype, the father's karyotype was 46,XY,t(7;15)(p10;q10). The patient received micro-array study, and an increase of 57,963 kbp encompassing the 7p22. 3p11. 1 region was identified.

When the patient turned seven months old, her saturation values dropped to 60% and she began to experience spells. The patient, who had developmental retardation, underwent a left Blalock-Taussig aortopulmonary shunt procedure using a 4-mm Goretex graft. The patient's saturation levels were within the normal ranges. When the patient became 18 months old, she underwent cardiac catheterisation and it was decided to perform total correction. Afterwards, a total correction surgery was performed via sternotomy and transatrial approach using a transannular patch and monocusp. No problems were identified in the follow-up echocardiographic exam.

The patient's physical exam that was done at the age of 21 months revealed dolichocephaly, a wide and protruding forehead, hypertelorism, a depressed nasal bridge, anteverted nostrils, low-set and dysplastic ears, downturned corners of mouth, a high palate, micrognathia, brachydactyly, bilateral transverse single line on the hands, dimples on the hands, ankles, elbows, and back as well as hypotony. Furthermore, the patient's fontanelle had not yet closed (8x4 cm). The patient was observed to be behind in terms of neuromotor development steps. She could not hold her head upright or speak. The patient is still under outpatient follow-up. Signed informed consent forms were obtained from the family members to allow the use of clinical findings, laboratory test result and images.

## Discussion

Trisomy 7p is a rarely seen genetic disease that develops due to the partial or full duplication of the shorter arm of the chromosome 7, which involves many systems. It was reported for the first time in the year 1968 in the literature. Most cases develop as a result of the malsegregation of parental balanced translocations.<sup>2,6,7</sup> For our case, it was identified that the father was the carrier of a balanced translocation and that the p arm of the chromosome 7 was triplicated due to the inheritance of an imbalanced product by the child. Parentally inherited balanced-looking changes, regardless of gender, may present with different clinical pictures that may vary according to the chromosomal content after abnormal gamete formation. In our case, der15 was detected after abnormal gamete development in a balanced-looking healthy t(7;15)(p10;q10) father. Chromosome analysis should be done in such cases, and

families should be informed about possible situations before pregnancy.

The clinical findings of the trisomy 7p syndrome have been well-defined. Patients may present with abnormalities of the cranio-fascial, musculoskeletal, genital, ocular, and cardiovascular systems.<sup>8,9</sup> Half of the cases are lost during the infancy period, and nearly half of them develop mental retardation.<sup>9</sup> While the clinical findings may vary per the size of duplication, the most frequent complications develop in the intrauterine period and as a result of the musculoskeletal system involvement associated with the abnormal muscle tone in post-natal life. Hypotony may be seen in one-third of patients.<sup>7</sup> Our patient also had hypotony. The primary cranio-fascial abnormalities seen in cases include micrognathia, hypertelorism, low-set and malformed ears, a large fontanelle and wide sutures.<sup>1,7,10</sup> The findings in our case were also consistent with the literature. Severely large front fontanelles that do not close are specifically the most characteristic finding in patients with trisomy 7b syndrome.<sup>1</sup> The patient's front fontanelle was still open during her exam performed at 21 months of age, and it was rather large. A large front fontanelle that closes late may also present with different genetic syndromes such as trisomy 13, trisomy 18, achondroplasia, and campomelic dysplasia; however, trisomy 7 should also be considered for differential diagnosis in such a situation.

Various cardiovascular abnormalities may be seen in more than one-third of trisomy 7 patients.<sup>3</sup> A study evaluating the trisomy 7 patients reported the presence of cardiovascular abnormalities in 43% of patients. The most frequently observed abnormalities include atrial septal defect, ventricular septal defect, and patent ductus arteriosus. In the literature, patients with trisomy 7b were also reported to have coarctation of the aorta, ToF, pulmonary and aortic valve stenosis, double inlet left ventricle, and dextrocardia. The spectrum of abnormalities suggests that multiple segments on 7p may be associated with normal development of the heart.<sup>2,10</sup> In our case, ToF was present and it was surgically treated with success. A literature review showed that the association of trisomy 7p with ToF is very rare.

Many genetic and chromosomal syndromes may accompany ToF. Approximately 15% of cases are syndromic cases. These may include the DiGeorge syndrome, trisomy 21, 18, and 13 as well as the VACTERL and CHARGE syndromes.<sup>5</sup> A study looking at patients with syndromic ToF reported that hypoplastic pulmonary arteries, aortic dilatation, and major aortopulmonary collateral arteries were more frequent compared to those without syndrome and that the cardiac phenotype was associated with the underlying genetic profile. Similarly, it was reported that patients with ToF had a higher need for staged surgery due to the high frequency

of hypoplastic pulmonary artery.<sup>5</sup> In our case, it was also required to perform a systemic pulmonary arterial shunt procedure prior to total repair due to the low saturation in early infancy period. Therefore, staged surgery was performed.

In conclusion, patients diagnosed with trisomy 7p should certainly be scheduled for an echocardiographic exam and be scanned for any CHDs that may accompany it. The CHDs that most frequently accompany this syndrome include atrial septal defect, ventricular septal defect, and patent ductus arteriosus. Yet, it should be known that ToF may also be present, albeit rarely. In patients diagnosed with ToF, one must act with caution with respect to the associated chromosomal and genetic abnormalities, as well. It should be taken into account that ToF, the most frequently encountered cyanotic disease, may be associated with many syndromes and such patients more frequently require palliative intervention.

**Acknowledgements.** None.

**Author contribution. Study conception and design:** OG, MS, TAD.

**Data collection:** OG, TAD.

**Analysis and interpretation of results:** MS, TAD.

**Draft manuscript preparation:** OG, MS, TAD.

All authors reviewed the results and approved the final version of the manuscript.

**Financial support.** This research received no specific grant from any funding agency, commercial or not-for-profit sectors.

**Conflict of interest.** The author has no conflict of interest.

**Ethical standards.** This case description does not contain any study with animal performed by any of the authors. All applicable and international, national, and/or institutional guidelines for the case were followed. The procedure performed in the case description was in accordance with the ethical standards of the institutional and/or research committee and with the declaration and with

the 1964 Helsinki declaration and its later amendments or comparable ethical standards.

Consent was obtained from the parents of the individual included in the study.

## References

1. Wilde JR, Teele RL, Aftimos S. Greater trochanteric stippling in trisomy 7p. *Pediatr Radiol* 2006; 36: 863–865.
2. Schmidt B1, ten Cate FUDink, Weiss M, Koehler U. Cardiac malformation of partial trisomy 7p/monosomy 18p and partial trisomy 18p/monosomy 7pin siblings as a result of reciprocal unbalanced malsegregation—and review of the literature. *Eur J Pediatr* 2012, 171:1047–1053.
3. Ozgun MT, Batukan C, Asbug M, Akgun H, Caglayan O, Dundar M. Prenatal diagnosis of a fetus with partial trisomy 7p. *Fetal Diagn Ther* 2007; 22: 229–232.
4. van der Ven JPG, van den Bosch E, Bogers AJCC, Helbing WA. Current outcomes and treatment of tetralogy of fallot. *F1000Res* 2019; 8: F1000 Faculty Rev-1530. doi: [10.12688/f1000research.17174.1](https://doi.org/10.12688/f1000research.17174.1).
5. Athanasiadis DI, Mylonas KS, Kasparian K, et al. Surgical outcomes in syndromic tetralogy of fallot: A. Systematic Review and Evidence Quality Assessment. *Pediatr Cardiol* 2019; 40: 1105–1112.
6. Arens YH, Toutain A, Engelen JJ, et al. Trisomy 7p: report of 2 patients and literature review. *Genet Couns* 2000; 11: 347–354.
7. Kozma C, Haddad BR, Meck JM. Trisomy 7p resulting from 7p15;9p24 translocation: report of a new case and review of associated medical complications. *Am J Med Genet* 2000; 91: 286–290.
8. Papadopoulou E, Sifakis S, Sarri C, et al. A report of pure 7p duplication syndrome and review of the literature. *Am J Med Genet A* 2006; 140: 2802–2806.
9. AlFardan J, Brown K, Gessner J, Lunt B, Scharer G. Small duplication of chromosome (7)(p22.1p22.2) and consideration of a dup 7p syndrome critical region. *Clin Dysmorphol* 2011; 20: 217–221.
10. Lurie IW, Schwartz MF, Schwartz S, Cohen MM. Trisomy 7p resulting from isochromosome formation and whole-arm translocation. *Am J Med Genet* 1995; 55: 62–66.