

# Nasal mites (Mesostigmata: Rhinonyssidae) in African penguins (*Spheniscus demersus*)

Ralph Eric Thijl Vanstreels<sup>1,2</sup>, Heather Proctor<sup>3</sup>, Albert Snyman<sup>4</sup>,  
Renata Hurtado<sup>4,5</sup>, Katrin Ludynia<sup>4,6</sup>, Nola J. Parsons<sup>4</sup> and Pierre A. Pistorius<sup>1,2</sup>

## Research Article

**Cite this article:** Vanstreels RET, Proctor H, Snyman A, Hurtado R, Ludynia K, Parsons NJ, Pistorius PA (2019). Nasal mites (Mesostigmata: Rhinonyssidae) in African penguins (*Spheniscus demersus*). *Parasitology* **146**, 121–127. <https://doi.org/10.1017/S0031182018000999>

Received: 3 April 2018

Accepted: 10 May 2018

First published online: 20 June 2018

### Key words:

Arthropod; Mesostigmata; respiratory disease; Rhinonyssidae; seabird; South Africa; Spheniscidae

### Author for correspondence:

Ralph Eric Thijl Vanstreels, E-mail: [ralph\\_vanstreels@yahoo.com.br](mailto:ralph_vanstreels@yahoo.com.br)

<sup>1</sup>Marine Apex Predator Research Unit (MAPRU), Institute for Coastal and Marine Research, Nelson Mandela University, Port Elizabeth, Eastern Cape, South Africa; <sup>2</sup>Department of Zoology, DST-NRF Centre of Excellence at the FitzPatrick Institute for African Ornithology, Nelson Mandela University, Port Elizabeth, Eastern Cape, South Africa; <sup>3</sup>Department of Biological Sciences, University of Alberta, Edmonton, Alberta, Canada; <sup>4</sup>Southern African Foundation for the Conservation of Coastal Birds (SANCCOB), Cape Town, Western Cape, South Africa; <sup>5</sup>Institute of Research and Rehabilitation of Marine Animals (IPRAM), Cariacica, Espírito Santo, Brazil and <sup>6</sup>Department of Biological Sciences, University of Cape Town, Cape Town, Western Cape, South Africa

### Abstract

Rhinonyssids are obligate haematophagous mites that parasitize the nasal cavity of vertebrates, and occur in a wide range of birds worldwide. Two species of nasal mites are known to occur in penguins: *Rhinonyssus sphenisci*, which has been recorded from Humboldt and Magellanic penguins (*Spheniscus humboldti* and *S. magellanicus*, respectively), and *Rhinonyssus schelli*, which has been recorded in Adélie and Gentoo penguins (*Pygoscelis adeliae* and *P. papua*, respectively). We examined the nasal cavity of African penguins (*Spheniscus demersus*) that died while under care at a rehabilitation centre ( $N = 40$ ) or that were found dead at breeding colonies ( $N = 67$ ). Nasal mites were found in the nasal cavity and/or paranasal of sinuses of 21 penguins, some of which had signs of mild-to-moderate sinusitis. Prevalence was higher in juveniles (29%) and adults (27%) than in chicks (10%). Mean intensity was  $5.9 \pm 12.9$  mites per infected host (range 1–60). The mites presented morphological characteristics that were at times consistent with either *R. sphenisci* or *R. schelli*, and therefore we conservatively classified them as '*R. sphenisci* sensu lato'. Our morphometric results raise the question of whether the specific status of *R. schelli* is justified.

## Introduction

Several families of mites (Arachnida: Acariformes, Parasitiformes) parasitize the nasal cavity of vertebrates, with more than 500 species recorded in birds (Fain, 1994). Rhinonyssidae (Mesostigmata) is the most diverse family of nasal mites found in birds, comprising eight genera that occur in a wide range of non-ratite birds worldwide (Krantz, 1978). Rhinonyssids are obligate haematophagous parasites that have no off-host stage and are transferred by direct contact between birds. They are slow-moving mites that live on the highly vascularized nasal epithelium of the nasal turbinates, but some species also invade the tracheal tissues, lungs and body cavity (Porter and Strandtmann, 1952; Krantz, 1978). Despite causing some trauma to the nasal epithelium, only a few rhinonyssid infections are considered significantly pathogenic [e.g. *Sternosoma tracheacolum* (Lawrence)] (Stephan *et al.*, 1950; De Rojas *et al.*, 2002).

Two named species of nasal mites have been collected from the nasal cavities of penguins (Aves: Spheniscidae). *Rhinonyssus sphenisci* Fain and Mortelmans was described from a Humboldt penguin [*Spheniscus humboldti* (Meyen)] that was originally caught in Peru but died in captivity in Belgium (Fain and Mortelmans, 1959). This species has since been recorded in Magellanic penguins [*Spheniscus magellanicus* (J.R. Forster)] in São Paulo (Amaral and Rebouças, 1974) and Rio Grande do Sul, Brazil (Gastal *et al.*, 2017). The second species, *Rhinonyssus schelli* (Fain and Hyland), was initially described from Adélie penguins [*Pygoscelis adeliae* (Hombron & Jacquinet)] from Queen Maud Land, Antarctica (Fain and Hyland, 1963), and it was subsequently recorded in Adélie penguins from Victoria Land, Antarctica (Wilson, 1967) and in Gentoo penguins [*Pygoscelis papua* (J.R. Forster)] from South Georgia (Wilson, 1970) and Anvers Island in the Antarctic Peninsula (Wilson, 1971). *Rhinonyssus schelli* was originally described as a subspecies of *R. sphenisci* by Fain and Hyland (1963) but was subsequently raised to species level by Wilson (1967).

In this study, for the first time, we report the infection of African penguins [*Spheniscus demersus* (Linnaeus)] by a nasal mite, *R. sphenisci* sensu lato. We furthermore provide data on the epidemiology and morphology of this parasite.

## Materials and methods

Seabirds are regularly admitted for rehabilitation to the Cape Town facility (33°50'02''S 18°29'29''E) of the Southern African Foundation for the Conservation of Coastal Birds (SANCCOB). For January to October 2017, in addition to routine examinations, particular

attention was paid to the occurrence of nasal mites. Penguins examined included those admitted as live rescues from breeding colonies or along the coast of the Western Cape province but which died while under care ( $N = 40$ ). Live penguins underwent rehabilitation following standardized protocols (Parsons and Underhill, 2005); depending on their age and health status, penguins receive antiparasitic treatment upon admission (ivermectin  $0.2 \text{ mg kg}^{-1}$  PO) and treatment was repeated after 14 days. In addition to birds deceased while under care, recently deceased penguins found at breeding colonies also underwent post-mortem examination ( $N = 67$ ).

Carcasses were necropsied following standardized protocols (Hocken, 2002) and their heads were removed, stored in individual plastic bags and frozen for later analysis. Cause of death was classified into the following categories: infection (e.g. air sacculitis, pneumonia, septicemia), debilitation (e.g. starvation, dehydration), trauma (e.g. predation, blunt force trauma, drowning) or unknown. Sex was determined through the dissection of gonads. Age class was classified according to plumage and other external characteristics (P1 = small chicks with open eyes and primary downy plumage, P2 = medium-to-large chicks with secondary downy plumage, P3 = large chicks with <50% fledging plumage, P4 = large chicks with more than 50% fledging plumage, juvenile = blue/grey plumage, adult = black-and-white plumage) (García-Borboroglu and Boersma, 2013; Sherley *et al.*, 2014). Body condition was classified into five categories based on the quantity of chest muscle and fat deposits (Clements and Sanchez, 2015).

The penguin heads were later thawed and the nasal cavity and paranasal sinuses were dissected and thoroughly examined, with all mites collected in 70% ethanol. The number of mites found in the following anatomical sites was recorded (see Supplementary File S1 for illustrations): nasal cavity, ophthalmic sinus (combination of the ophthalmicus, mesentmoidale and frontale components), antorbital sinus, lacrimal sinus and sub-orbital sinus (Witmer, 1995; Witmer and Ridgely, 2008). All mites were examined under the light microscope to evaluate general morphological characteristics. A subset of 42 mites from four individuals were further examined for detailed morphological analysis and species identification. Mites were removed from ethanol, cleared in 85% lactic acid for 1–24 h depending on the degree of original opacity and mounted in a polyvinyl alcohol medium (6371A, BioQuip Products, Rancho Dominguez, CA, USA). Slides were cured on a slide warmer at about  $40^\circ\text{C}$  for 3–4 days. Slide-mounted specimens were examined on a Leica DMLB compound microscope with differential interference contrast at  $400\times$  magnification. Species-level identifications were made using an identification key (Pence, 1975) and descriptions from the primary literature. A subset of 14 mites were photographed and the maximum length and maximum width of the dorsal, sternal and genital shields were measured with the aid of ImageJ 1.50 (Schneider *et al.*, 2012). These measurements were also obtained from the photographs of *R. spheniscus* from Magellanic penguins in Gastal *et al.* (2017). Scatter plots and principal component analysis were used to evaluate the morphometric differences of nasal mites from penguin species based on the measurements provided in the literature and those estimated in this study. To better visualize the palptarsus chaetotaxy, an additional six females were mounted and pressed firmly under the cover slip to flatten the palp.

A high-resolution composite image was prepared by merging a series of photographs at  $400\times$  magnification with the Photomerge tool of Photoshop CS6 (Adobe Systems Inc., San Jose, CA, USA). To represent the three-dimensional characteristics of the gnathosoma, a series of photographs taken at different focal distances was consolidated into a single image using the Z Project tool (minimum intensity) of ImageJ 1.50. Photoshop



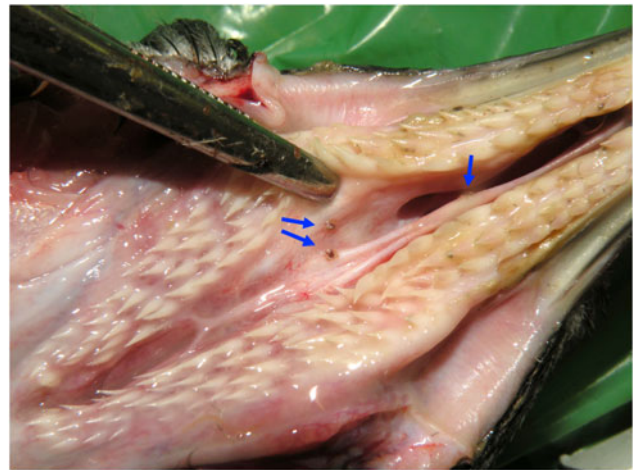

**Fig. 1.** Nasal mites (blue arrows) in the choanal slit of an African penguin (*Spheniscus demersus*). Photo: R.E.T. Vanstreels.

CS6 was used to create a series of photographs of the palptarsus chaetotaxy.

Prevalence, mean abundance and mean intensity were estimated (Bush *et al.*, 1997). The  $\chi^2$  tests were used to evaluate whether the presence of nasal mites was associated with the following variables: type of carcass (carcass collected in the field, bird deceased during rehabilitation), location (Boulders Beach, Stony Point, other locations), cause of death (infection, debilitation, trauma, unknown), sex (male, female), age group (chick, juvenile, adult), chick stage (P1, P2, P3, P4), body condition (emaciated, thin, moderate, good, fat) and anti-parasitic treatment (not received, single dose, two doses). Significance level was  $P \leq 0.05$  for all tests.

## Results

Nasal mites were recorded in penguin carcasses collected at Boulders Beach ( $34^\circ12'S$   $18^\circ27'E$ ) and Stony Point ( $34^\circ23'S$   $18^\circ54'E$ ), as well as in live penguins admitted for rehabilitation from Boulders Beach, Stony Point, Langebaan ( $33^\circ03'S$   $18^\circ02'E$ ), Clifton ( $33^\circ56'S$   $18^\circ22'E$ ) and Silverstroomstrand ( $33^\circ35'S$   $18^\circ21'E$ ). Infection by nasal mites was recorded in all age groups; the youngest infected bird was a P1 chick (<15 days old; see Sherley *et al.*, 2014) weighing 240 g found dead at Stony Point.

Nasal mite prevalence was 19.6% (21 infected penguins out of 107 examined), mean abundance was  $1.16 \pm 6.06$  mites/examined host (mean  $\pm$  s.d.) and mean intensity was  $5.90 \pm 12.86$  mites/infected host (ranging from 1 to 60). The mites were occasionally visible by forcefully opening the choanal slit (Fig. 1), but more frequently, they could only be detected by thoroughly dissecting and examining the nasal cavity and paranasal sinuses. Mites were present in the nasal cavity of all the 21 infected birds (mean intensity  $3.95 \pm 6.34$  mites, range 1–28). In some of these birds, mites were also present in the ophthalmic (four birds; mean intensity  $9.00 \pm 15.34$  mites, range 1–32), antorbital (one bird; three mites) and lacrimal sinuses (one bird; two mites).

The only variable that was significantly associated with the presence of nasal mites was age group ( $\chi^2 = 6.182$ ,  $df = 2$ ,  $P = 0.045$ ), with chicks having a lower prevalence (9.8%; 4/41) than juveniles (29.4%; 5/17) and adults (26.7%; 12/45). Mean abundance was  $0.09 \pm 0.29$  in chicks,  $4.82 \pm 14.74$  in juveniles and  $0.84 \pm 1.73$  in adults. All infected chicks had one mite each, and mean intensity was  $16.40 \pm 25.13$  in juveniles (range 1–60) and

**Table 1.** Summary of the maximum length and width of the shields (in micrometres) of *Rhinonyssus sphenisci* sensu lato recovered from African penguins (*Spheniscus demersus*) ( $n = 14$ )

	Dorsal shield		Sternal shield		Genital shield	
	Length	Width	Length	Width	Length	Width
Mean	596.00	491.86	134.07	147.86	252.29	193.43
s.e.	9.85	8.42	2.77	4.11	2.42	5.24
s.d.	36.86	31.51	10.36	15.36	9.04	19.62
Median	596.50	503.50	133.00	154.00	252.50	192.00
Minimum	532	412	113	115	228	165
Maximum	672	532	150	168	262	237

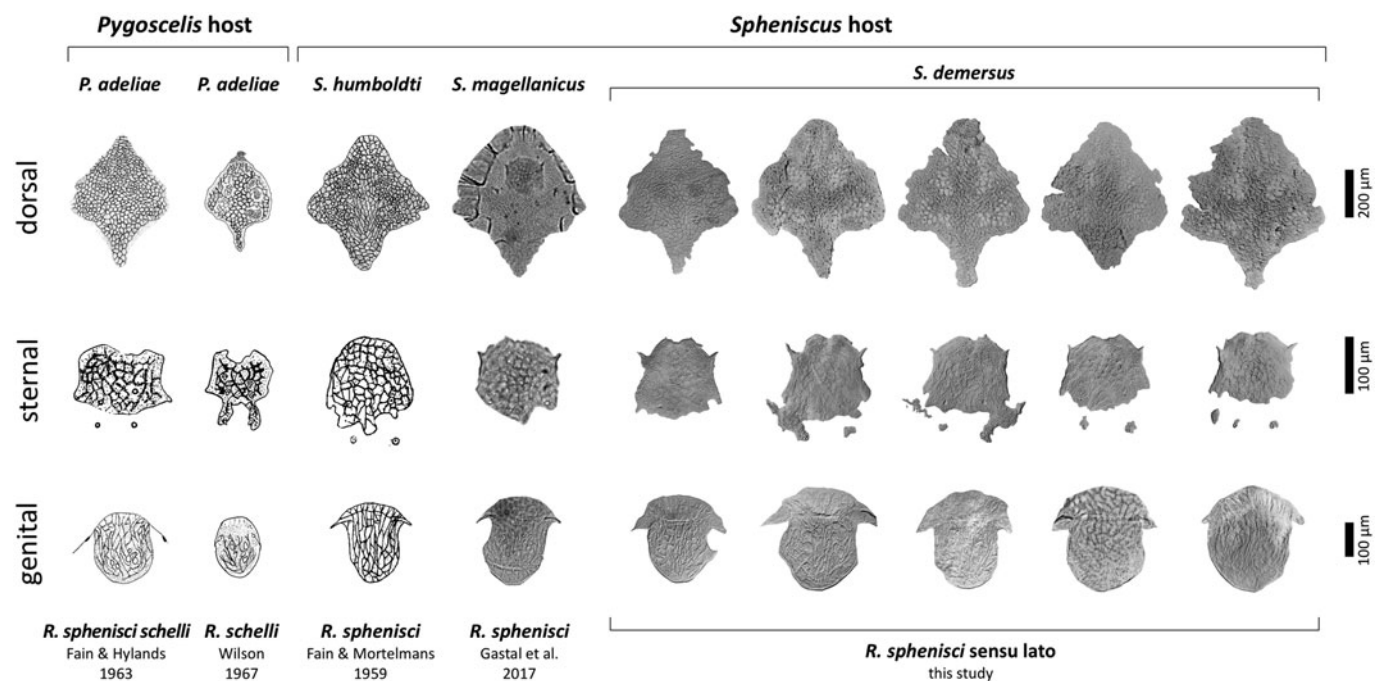

**Fig. 2.** Comparison of the morphology of the dorsal, sternal and genital shields of *Rhinonyssus* mites recovered from penguins.

$3.17 \pm 1.99$  in adults (range 1–6). The remaining variables tested were not significantly associated with the presence of nasal mites: type of carcass ( $P = 0.940$ ), location ( $P = 0.468$ ), cause of death ( $P = 0.140$ ), sex ( $P = 0.833$ ), chick stage ( $P = 0.458$ ), body condition ( $P = 0.230$ ), anti-parasitic treatment ( $P = 0.466$ ). There were four cases where penguins had nasal mites in spite of having received anti-parasitic treatment (ivermectin single dose upon admission), however in these cases the birds died <3 days post-admission.

Mites were identified as *R. sphenisci* sensu lato based on the following characteristics and comparison to illustrations and measurements in Fain and Mortelman (1959) and Fain and Hyland (1963): stigmatal openings dorsal, peritreme absent but stigmatal opening surrounded by a small chitinized ring, genital shield present in the female, chelicerae approximately uniform in diameter with two robust digits, posterior adhesive disk absent, tritosternum absent, sternal shield well developed and approximately rectangle-shaped, dorsal shield diamond-shaped with irregular contours, ventral opisthosomal setae with distinctively thickened bases, anus terminal with two dorsally positioned setae. Ventral opisthosomal setae were counted in 11 individuals and ranged from 31 to 45. Individual measurements of dorsal, sternal and

genital shields are provided in Supplementary File S3 and high-resolution photographs are provided in Supplementary File S4. There was a considerable variation in the morphology of the dorsal, sternal and genital shields, as illustrated in Fig. 2, and the measurement of the shields is summarized in Table 1 and compared in Fig. 3. Figure 4 illustrates the palptarsus chaetotaxy; because the three-dimensional nature of this structure renders it difficult to faithfully represent it in a single photograph; a series of photographs is provided in Supplementary File S5.

## Discussion

We documented, for the first time, the occurrence of nasal mites in African penguins. These mites were relatively frequent in all age classes, albeit at varying prevalence and intensity, and across breeding locations on the Western Cape province of South Africa.

## Morphology and taxonomy

Thus far, *R. sphenisci* has only been reported from *Spheniscus* penguins (*S. humboldti* and *S. magellanicus*), whereas *R. schelli* has only been reported from *Pygoscelis* penguins (*P. adeliae* and



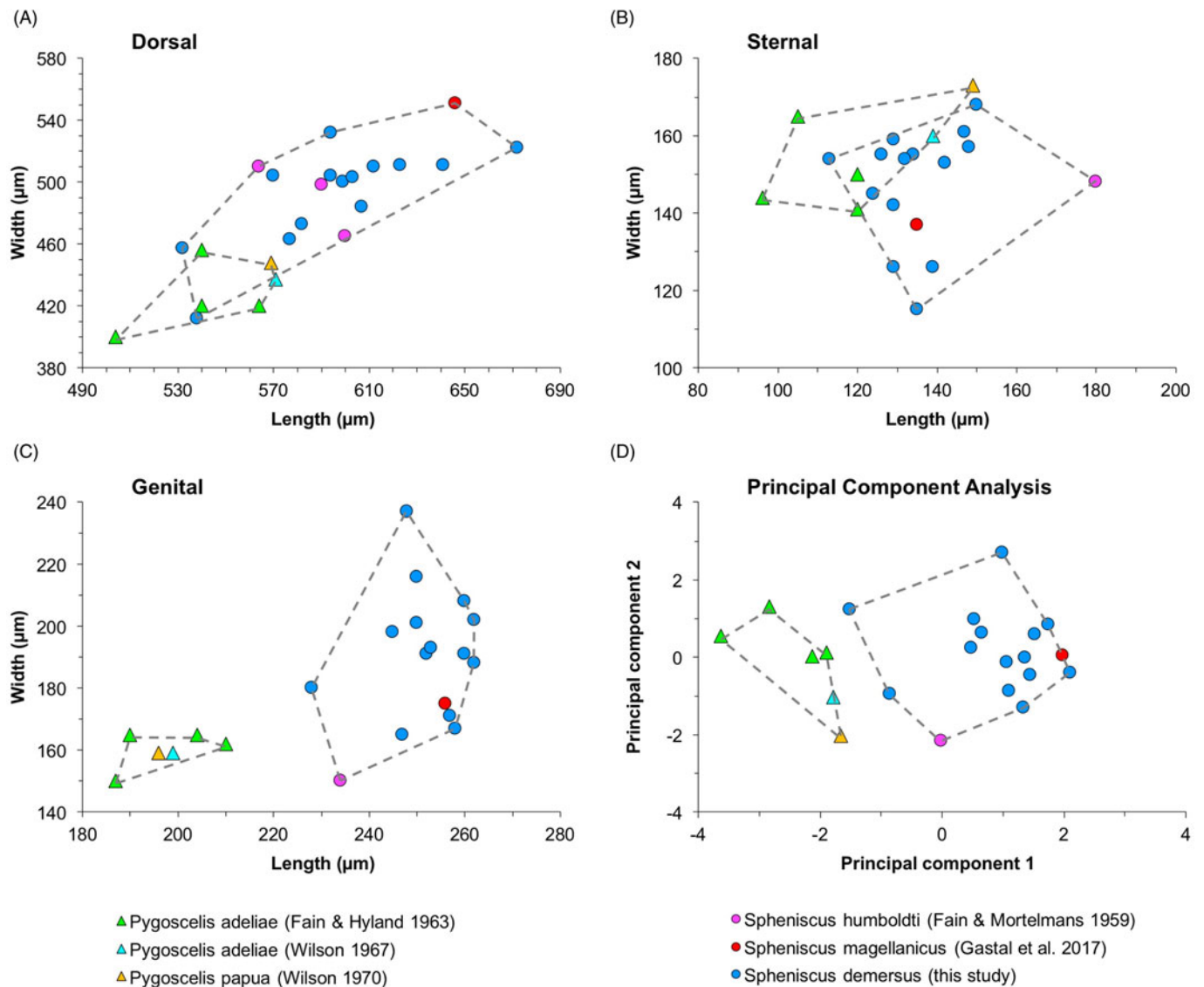

**Fig. 3.** Scatter plots of the maximum length and width of the (A) dorsal, (B) sternal and (C) genital shields of *Rhinonyssus* mites recovered from *Pygoscelsis* and *Spheniscus penguins*, and (D) plot of the two first principal components of these measurements.

*P. papua*). The two mite species share a range of morphological characteristics, but according to Fain and Hyland (1963), seven criteria can be used to differentiate them (bearing in mind that these authors described *schelli* as a subspecies of *R. sphenisci*): (1) *R. schelli* has a smaller body; (2) *R. schelli* has a shorter and wider sternal shield, with the width being greater than the length (whereas the opposite is true for *R. sphenisci*); (3) *R. schelli* has a dorsal shield that is longer and narrower on the posterior part; (4) *R. schelli* has a shorter genital shield, the posterior edges are wider and the lateral edges are rounder; (5) *R. schelli* has fewer ventral opisthosomal setae; (6) *R. schelli* has thicker and more closely spaced palps, a shorter and thicker palp tarsus, and a shorter gnathosomal base; and (7) *R. schelli* has a distinct chaetotaxy of the palp tarsus, with the outer seta being replaced by a soft spine.

The characteristics mentioned in criteria (1) and (6) can vary substantially depending on whether the mite was oviparous and the pressure exerted by the cover slip when the slide is mounted, and therefore may not be reliable for species identification. The sternal shield (criterion 2) of the specimens in this study had a width that was similar to, or marginally greater, than its length, with extensive individual variability that resulted in morphometric overlap with both *R. sphenisci* and *R. schelli* (Fig. 3B). The

dorsal shield (criterion 3) of the specimens in this study was generally longer (and wider) than the measurements available for *R. schelli*, but as for the sternal shield, there was a significant individual variation that resulted in some morphometric overlap (Fig. 3A). It is worth noting that the dorsal shield of some of the specimens in this study presented relatively narrow posterior parts, forming a shape that resembles the illustrations of *R. schelli* (Fig. 2). The length of the genital shield (criterion 4) was the only morphometric parameter that was unambiguously different between rhinonyssids from *Spheniscus penguins* (including the specimens in this study) and those from *Pygoscelsis penguins* (Fig. 3C). However, in some of the specimens examined in this study, the posterior and lateral edges of the genital shield were wide and rounded, with an overall shape that resembles the illustrations of *R. schelli* (Fig. 2). The number of ventral opisthosomal setae (criterion 5) is reportedly 53 in the holotype of *R. sphenisci* (Fain and Mortelmans, 1959), 45 in *R. sphenisci* recovered from Magellanic penguins (Gastal *et al.*, 2017) and 32–45 in *R. schelli* (Fain and Hyland, 1963), whereas the specimens in this study had 31–45 setae.

The original illustrations of the palp tarsus chaetotaxy of *R. sphenisci* and *R. schelli* (criterion 7) show that both species have



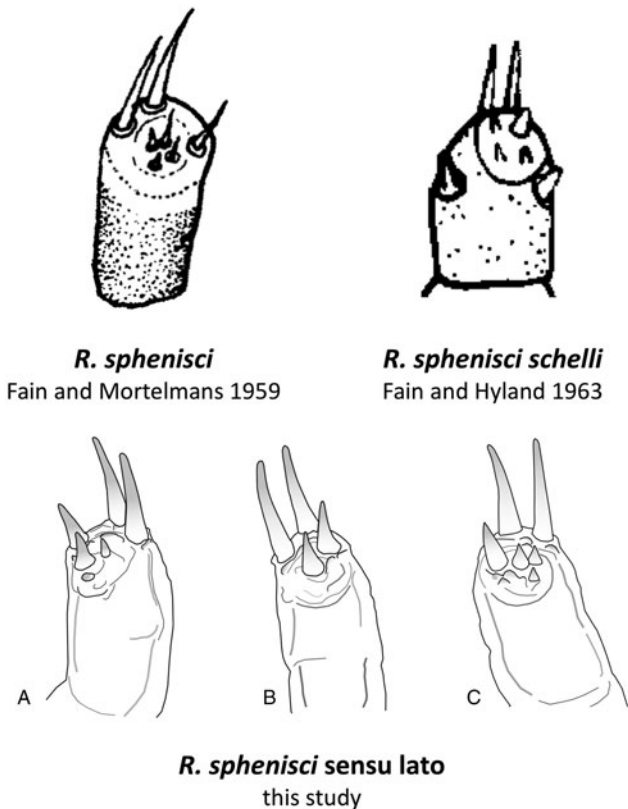

**Fig. 4.** Comparison of the palp tarsal chaetotaxy of *Rhinonyssus* mites recovered from penguins. The top two illustrations are taken from the original descriptions of *Rhinonyssus sphenisci* and *R. sphenisci schelli*, and the bottom three are from the specimens observed in the present study.

two long setae and a clearly defined round pad with four short setae (Fig. 4). In *R. sphenisci*, the illustration shows one additional medium-sized lateral seta, and the four setae within the round pad have a similar length and width. On the other hand, in *R. schelli*, there are an additional two medium-sized lateral setae, and one of the setae within the round pad is larger than the other three. In the specimens examined in this study, the presence of two long setae and two medium-sized lateral setae was consistently observed in most specimens; however, the presence of a round pad with short setae was not clearly discernible (e.g. Fig. 4A and B). Only in one of the 44 examined palp tarsi (from  $N = 22$  female mites), there was a discernible round pad (Fig. 4C), but the setae within it varied considerably in size. It is therefore clear that there is a variation in the chaetotaxy of palp tarsi of the specimens in this study, and that the presence of a round pad is either inconsistent or its discernibility is highly dependent on the orientation of the palp when the specimen is mounted.

The specimens examined in this study therefore present an ambiguous morphology, with some characteristics being more consistent with *R. sphenisci*, whereas others are more consistent with *R. schelli*. With the exception of the length of the genital shield, the shield measurements of the specimens in this study overlapped with those of both species. We therefore conservatively classify our specimens as '*R. sphenisci sensu lato*' (encompassing *R. sphenisci sensu stricto* and *R. schelli*). Our observations raise the question of whether Wilson's (1967) raising of *R. sphenisci schelli* to specific status was justified. Unfortunately, at present, there is no sufficient information on morphological variability of *R. sphenisci* and *R. schelli* from their type hosts to allow for a conclusion on this matter. Future studies evaluating variation in the morphology of rhinonyssid



**Fig. 5.** Parental feeding likely provides opportunities for the transmission of nasal mites to penguin chicks. Photo: R. Hurtado.

mites from other penguin species and characterizing them genetically would therefore be valuable in order to determine the appropriate taxonomy for these parasites.

While it is unclear whether *R. schelli* and *R. sphenisci* are distinct species or represent regional or host-specific variations within a single species, it is worth noting that the existence of morphological differences between the rhinonyssid mites of *Pygoscelis* and *Spheniscus* penguins is consistent with the evolutionary history and geographic distribution of these hosts. The penguin lineages that evolved into the *Pygoscelis* and *Spheniscus* genera diverged *c.* 12 million years ago, whereas the species of *Pygoscelis* diverged *c.* 6.1 million years ago and those of *Spheniscus* diverged only *c.* 1.6 million years ago (Gavryushkina *et al.*, 2017). At present, these genera occupy different geographic regions (*Pygoscelis* spp. are Subantarctic/Antarctic, whereas *Spheniscus* spp. are tropical/temperate) and are sympatric in only a few areas (the breeding distribution of *S. magellanicus* and *P. papua* overlap in some areas of Southern Chile and the Falkland/Malvinas Islands) (García-Borboroglu and Boersma, 2013). It is therefore reasonable to expect that there is little current opportunity for gene flow among the rhinonyssid mites of penguins from these two genera.

### Epidemiology and pathology

We found nasal mites to be remarkably common in African penguins (*c.* 27% in juveniles and adults) when the nasal cavity and paranasal sinuses were thoroughly dissected and examined. Because the nasal mites were recorded in chick carcasses recovered from breeding colonies, it is clear that the infection naturally occurs at a relatively young age, presumably with mites being transmitted to the chicks when they introduce their beak into their parents' beaks to obtain regurgitated food (Fig. 5). However, the prevalence of nasal mites in African penguins was significantly lower in chicks (9%) than in juveniles and adults (*c.* 27%), suggesting that there must be additional opportunities for the transmission of nasal mites in later stages of life, perhaps through courtship behaviour, allopreening, or when penguins sleep in close proximity to one another.

The prevalence of nasal mites in juvenile (17.6%) and adult (12.5%) Magellanic penguins in wintering waters in southern Brazil (Gastal *et al.*, 2017) is considerably lower than that in juvenile (29.4%) and adult (26.7%) African penguins in this study. This could be related to the fact that the African penguin is a sedentary species, consistently returning to the colony during the non-breeding season, whereas the Magellanic penguin is a migratory species that only returns to the colony in the breeding

season (García-Borboroglu and Boersma, 2013). A possible hypothesis is that as the Magellanic penguins spend time away from their breeding colony, they are able to gradually eliminate some of the nasal mites (through their immune response, mucus shedding and sneezing), and by the time they arrive in Brazilian waters, the prevalence has substantially decreased. In contrast, by frequently returning to the colony and closely interacting with other individuals, the African penguin would have more opportunities for re-infection and sustained transmission of nasal mites. Comparative studies of the seasonal distribution of nasal mites in penguin species with different migratory behaviour would therefore be valuable to elucidate the ecology of these parasites. Additional studies would also be important to evaluate if nasal mites are similarly common in African penguins in other regions of the species' distribution (Namibia and the Eastern Cape province of South Africa).

Most mites parasitized the nasal cavity and sometimes they could be seen without fully dissecting the nasal cavity (e.g. Fig. 1). Although several hundreds of African penguins are admitted for rehabilitation to SANCCOB each year, infection by nasal mites has never been noted in a live African penguin during veterinary procedures or routine handling. A possible explanation is that perhaps the nasal mites remain hidden in the upper respiratory tract in live penguins, and only wander into the choanal aperture after the host's death. It is worth noting that because nasal mites were sometimes located deeply within the paranasal sinuses (in one case as many as 32 mites were found in the ophthalmic sinus), it is possible that other sampling methods such as syringe-flushing the nasal cavity could lead to an underestimation of the infection intensity.

No mites were seen in the trachea, air sacs, lungs and body cavity of African penguins, and it is therefore unlikely that *R. sphenisci* sensu lato would lead to the same level of respiratory distress as is observed in lung-infecting species such as *S. tracheacolum* (Fain and Hyland, 1962; Krantz, 1978). Some of the penguins examined in this study presented a reddened nasal mucosa (Supplementary File S2), suggesting that the parasites can cause mild-to-moderate sinusitis. Because nasal mite infection could only be diagnosed post-mortem, we were unable to evaluate whether it was a mortality risk factor during rehabilitation. However, none of the infected birds died due to air sacculitis or pneumonia, and it would therefore seem that nasal mite infection does not predispose to opportunistic respiratory infections. Nevertheless, even if the presence of the mites in the nasal passages lacks lethal effects, it is safe to presume that the penguins experienced some level of discomfort. Medical treatment of these mites with anti-parasitic agents (e.g. ivermectin) might therefore benefit the welfare of penguins at rehabilitation centres and zoological collections (and perhaps improve the weight gain and recovery during rehabilitation).

## Conclusion

The African penguin is currently classified as an endangered species with <3% of the original population remaining and populations are still declining (Crawford *et al.*, 2011; Department of Environmental Affairs, 2013). It is striking that nasal mites may infect as many as one in four juveniles and adults in the Western Cape and yet remained unrecorded until now; this illustrates how there may be other parasites and pathogens that challenge the health of this species but are still unknown. Further studies on the pathogens that potentially impact the recovery of this species will therefore be important in order to successfully protect it.

**Supplementary material.** The supplementary material for this article can be found at <https://doi.org/10.1017/S0031182018000999>.

**Acknowledgements.** We wish to thank the many staff, collaborators, interns and volunteers at SANCCOB.

**Financial support.** SANCCOB is supported by a wide range of local and international donors including international zoos and aquaria, foundations and trusts, corporates and individuals. This research was supported by the National Research Foundation (PAP, RETV) and by a Natural Sciences and Engineering Research Council of Canada (NSERC) Discovery Grant (HP).

**Conflict of interest.** None.

**Ethical standards.** SANCCOB worked under annual permits for the transport and rehabilitation of seabirds from the Department of Environmental Affairs for this study.

## References

- Bush A, Lafferty K, Lotz J and Shostak A (1997) Parasitology meets ecology on its own terms: Margolis *et al.* revisited. *Journal of Parasitology* **83**, 575–583.
- do Amaral V and Rebouças M (1974) Notas sobre acaros rinonissídeos de aves brasileiras (Mesostigmata-Rhinonyssidae). *O Biológico* **40**, 52–56.
- Clements J and Sanchez JN (2015) Creation and validation of a novel body condition scoring method for the Magellanic penguin (*Spheniscus magellanicus*) in the zoo setting. *Zoo Biology* **34**, 538–546.
- Crawford RJM, Altwegg R, Barham BJ, Barham PJ, Durant JM, Dyer BM, Geldenhuys D, Makhado AB, Pichegru L and Ryan PG (2011) Collapse of South Africa's penguins in the early 21st century. *African Journal of Marine Science* **33**, 139–156.
- De Rojas M, Mora M, Ubeda J, Cutillas C, Navajas M and Guevara D (2002) Phylogenetic relationships in rhinonyssid mites (Acari: Rhinonyssidae) based on ribosomal DNA sequences: insights for the discrimination of closely related species. *Parasitology Research* **88**, 675–681.
- Department of Environmental Affairs (2013) *African Penguin Biodiversity Management Plan*. Cape Town, South Africa: Minister of Water & Environmental Affairs.
- Fain A (1994) Adaptation, specificity and host-parasite coevolution in mites (Acari). *International Journal for Parasitology* **24**, 1273–1283.
- Fain A and Hyland K (1962) The mites parasitic in the lungs of birds. The variability of *Sternostoma tracheacolum* Lawrence, 1948, in domestic and wild birds. *Parasitology* **52**, 401–424.
- Fain A and Hyland K (1963) Un nouveau parasite du Manchot d'Adelie (Acarina: Rhinonyssidae). *Bulletins de la Société Royale de Zoologie d'Anvers* **32**, 3–5.
- Fain A and Mortelmans J (1959) Acariens nasicoles nouveaux chez un Manchot d'Humboldt et un perroquet sud-américain. *Bulletins de la Société Royale de Zoologie d'Anvers* **12**, 13–18.
- García-Borboroglu P and Boersma PD (eds) (2013) *Penguins: Natural History and Conservation*. Seattle: University of Washington Press.
- Gastal SB, Mascarenhas CS, Vanstreels RET and Ruas JL (2017) *Rhinonyssus sphenisci* (Acari: Rhinonyssidae) in Magellanic penguin (*Spheniscus magellanicus*). *Polar Biology* **41**, 487–490.
- Gavryushkina A, Heath TA, Ksepka DT, Stadler T, Welch D and Drummond AJ (2017) Bayesian total-evidence dating reveals the recent crown radiation of penguins. *Systematic Biology* **66**, 57–73.
- Hocken AG (2002) *Post-Mortem Examination of Penguins*. Wellington: New Zealand Department of Conservation.
- Krantz GW (1978) *A Manual of Acarology*. Corvallis: Oregon State University Book Stores.
- Parsons NJ and Underhill LG (2005) Oiled and injured African penguins *Spheniscus demersus* and other seabirds admitted for rehabilitation in the Western Cape, South Africa, 2001 and 2002. *African Journal of Marine Science* **27**, 289–296.
- Pence DB (1975) *Keys, Species and Host List, and Bibliography for Nasal Mites of North American Birds (Acarina-Rhinonyssinae, Turbinoptinae, Speleognathinae, and Cytoditidae)*. *Special Publications of the Museum of Texas Tech University* **8**, 1–148.
- Porter J and Strandtmann R (1952) Nasal mites of the English sparrow. *Texas Journal of Science* **4**, 393–399.

- Schneider CA, Rasband WS and Eliceiri KW** (2012) NIH image to ImageJ: 25 years of image analysis. *Nature Methods* **9**, 671–675.
- Sherley RB, Waller LJ, Strauss V, Geldenhuys D, Underhill LG and Parsons NJ** (2014) Hand-rearing, release and survival of African penguin chicks abandoned before independence by moulting parents. *PLoS ONE* **9**, e110794.
- Stephan S, Kaschula V and Canham F** (1950) Respiratory acariasis of canaries. *Journal of the South African Veterinary Association* **21**, 103–107.
- Wilson N** (1967). Mesostigmata: Rhinonyssidae, Halarachnidae (nasal mites); Metastigmata: Ixodidae (ticks). In Gressitt J (ed), *Entomology of Antarctica*. Washington, DC: American Geophysical Union, pp. 41–49.
- Wilson N** (1970) Acarina: Mesostigmata: Halarachnidae, Rhinonyssidae of South Georgia, Heard and Kerguelen. *Pacific Insects Monograph* **23**, 71–77.
- Wilson N** (1971) Additional records of ectoparasites from Antarctica. *Pacific Insects Monograph* **25**, 17.
- Witmer LM** (1995) Homology of facial structures in extant archosaurs (birds and crocodylians), with special reference to paranasal pneumaticity and nasal conchae. *Journal of Morphology* **225**, 269–327.
- Witmer LM and Ridgely RC** (2008) The paranasal air sinuses of predatory and armored dinosaurs (Archosauria: Theropoda and Ankylosauria) and their contribution to cephalic structure. *The Anatomical Record* **291**, 1362–1388.