

## Langerhans' cell histiocytosis of the temporal bone: successful treatment of sensorineural hearing loss with low-dose radiotherapy

J K ZLODRE, A T M RENNIE\*, J D RAMSDEN

### Abstract

**Objective:** To present the successful treatment of sensorineural hearing loss secondary to Langerhans' cell histiocytosis with low-dose radiotherapy, and also the disparity between radiological resolution of Langerhans' cell histiocytosis lesions and lack of sensorineural hearing loss improvement, accompanied by a review of the literature on otolaryngological manifestations and management of Langerhans' cell histiocytosis.

**Case report:** Langerhans' cell histiocytosis is a multisystem disease which frequently causes osseous lesions in the temporal bones. Hearing loss is usually conductive but may be sensorineural with lesions of the petrous temporal bone. We present a case of sensorineural hearing loss secondary to Langerhans' cell histiocytosis affecting the labyrinth and internal auditory meatus, which resolved following radiotherapy. Contralateral sensorineural hearing loss in the same patient, previously treated with chemotherapy, did not resolve despite radiological resolution of the temporal bone lesions.

**Conclusion:** We suggest that timely radiotherapy for treatment of sensorineural hearing loss secondary to Langerhans' cell histiocytosis is an appropriate treatment option.

**Key words:** Histiocytosis; Langerhans-Cell; Radiotherapy; Hearing Loss, Sensorineural; Temporal Bone

### Introduction

In 1868, Paul Langerhans identified a non-pigmented dendritic cell present in the epidermis. These cells were subsequently identified as part of the immune system, functioning as a peripheral Major histocompatibility complex II (MHC-II) expressing antigen presenting cell.<sup>1</sup>

Several syndromes were subsequently described, and their common origin from Langerhans' cells was identified in 1953.<sup>2</sup> In 1987, the Histiocyte Society combined the previously used terms 'eosinophilic granuloma' (single organ involvement), 'Hand-Schuller-Christian's disease' (classically a triad of exophthalmos, diabetes insipidus and bone lesions), 'Letterer-Siwe's disease' (an aggressive, multisystemic form involving the liver and spleen in young children), and 'histiocytosis X' under the term 'Langerhans' cell histiocytosis'.<sup>3</sup>

There is a wide spectrum of Langerhans' cell histiocytosis, varying from isolated lesions to multisystemic disease with significant mortality.<sup>4</sup> Spontaneous disease regression has been described.<sup>5</sup> The exact aetiology of Langerhans' cell histiocytosis is not known, although smoking is recognised as the main risk factor for pulmonary Langerhans' cell histiocytosis.<sup>6</sup> The cells within lesions from various forms of Langerhans' cell histiocytosis have been shown to be of monoclonal origin.<sup>7</sup>

The majority of Langerhans' cell histiocytosis cases occur in children, but presentation in adults is becoming increasingly recognised.<sup>4</sup> Langerhans' cell histiocytosis can affect the lungs, bones, skin and mucous membranes, lymphoreticular system and central nervous system

(especially the hypothalamo-pituitary axis), with rarer reports of disease in the genitourinary and gastrointestinal tracts and thyroid.<sup>8</sup> The definitive diagnosis is established by biopsy of the tissue and positive staining for CD1 antigen, or observation of Birbeck granules on electron microscopy. A presumptive diagnosis may be made if the histological evidence points towards a clonal proliferation of Langerhans' cells in the biopsied tissue.<sup>3</sup> Staging of the disease should include a bone scan, radiographs of any suspicious bony lesions, chest radiograph, routine laboratory tests and possibly abdominal ultrasound.<sup>9</sup>

Osseous involvement is common in Langerhans' cell histiocytosis. A 50-year series of 314 Langerhans' cell histiocytosis cases (adult and paediatric) from the Mayo Clinic showed the occurrence of purely osseous disease to be 36 per cent, with a further 24 per cent of the total having osseous disease as part of multisystemic disease; similar results were found in another case series.<sup>4,8</sup> In the Mayo Clinic series, 94 of the 314 patients had disease in the bones of the skull: 28 parietal, 28 frontal, 26 temporal and 12 occipital.<sup>8</sup>

### Case report

A 49-year-old woman presented with a four-month history of left aural fullness and a three-week history of vertigo and disequilibrium.

The patient's otoscopic examination was normal. She had right-beating nystagmus and mild cerebellar signs, with a mean left-sided hearing loss of 50 dB.

From the Departments of Otorhinolaryngology and \*Neuroradiology, John Radcliffe Hospital, Oxford, UK.  
Accepted for publication: 21 April 2008. First published online 13 June 2008.

Magnetic resonance imaging (MRI) revealed a normal labyrinth but a lytic lesion in the left parietal bone. Computed tomography (CT) confirmed this lesion, and also identified diffuse abnormalities of the left petrous bone, including a focal defect in the squamous temporal bone, and thickened mastoid trabeculations (Figure 1a).

Biopsy of the parietal bone lesion confirmed Langerhans' cell histiocytosis. The patient was subsequently found to have diabetes insipidus, confirmed with a water deprivation test.

Skeletal scintigraphy identified other lesions in the right temporal and parietal bones, as well as the left humerus (Figures 1b and 1c).

The patient was treated with prednisolone and vinblastine for three months, as well as desmopressin (DDAVP). Her hearing loss did not improve, and she was left with a residual mean left-sided hearing loss of 68 dB.

The patient re-presented two years later with a right sensorineural hearing loss (SNHL) of 43 dB. Repeat imaging revealed several areas of bone destruction in the right petrous bone, although there were no lesions in the otic capsule (Figure 2). There was involvement of the external auditory canal with a polyp visible otoscopically, and bone erosion on CT. The left temporal bone appeared normal.

The patient was treated with prednisolone, aciclovir, aspirin and carbogen, and her right-sided hearing returned to normal over two weeks. The aural polyp settled with topical steroid treatment over the same time period. The patient subsequently received disease-modifying chemotherapy with azathioprine and methotrexate. This led to clinical remission, with a normal bone scintigram.

Three years later, the patient re-presented with a 10-day history of vertigo and hearing loss in the right ear. She had a mean right-sided hearing loss of 50 dB, and was commenced on prednisolone, betahistine and aciclovir on admission. Imaging revealed new destructive lesions in the posterior aspect of the otic capsule, adjacent to the crus commune, as well as the petrous apex adjacent to the internal auditory meatus (Figures 3a and 4). The previous bone changes identified on imaging three years previously had largely resolved (Figure 3b). Serial pure tone audiometry showed transient improvement in hearing over the next three days, but a further worsening two days later.

The patient was referred for urgent radiotherapy and received a course of 14 Gy in seven fractions to her right temporal bone. Her hearing transiently worsened following radiotherapy and then improved to a mean hearing level of 26 dB, although most of this hearing loss was at the high frequencies (70 dBHL at 4 kHz). Her vertigo settled at the same time.

### Discussion

The otorhinolaryngological manifestations of Langerhans' cell histiocytosis include aural discharge, localised swelling, vertigo, deafness, cutaneous lesions and cervical lymphadenopathy.<sup>10</sup> Sensorineural hearing loss is a rare manifestation, with the hearing loss usually being conductive secondary to obstruction of the external auditory meatus.<sup>11,12</sup> Involvement of the middle ear is most commonly due to secondary infection. This case demonstrated involvement of the otic capsule bone as well as, on the second presentation, the external auditory canal. The origin of temporal bone lesions is often around the mastoid and spreading anteriorly, and a site of origin in the endolymphatic sac has been proposed.<sup>13</sup> The otic capsule is often spared in Langerhans' cell histiocytosis, possibly because of its particularly dense bone structure, and disturbances in hearing and balance may be secondary to a perfusion defect due to pressure from surrounding granulation tissue.<sup>14</sup> There are five reported cases of sensorineural hearing loss in adults with little improvement in the sensorineural component of the hearing loss following treatment, including radiotherapy treatment in one case.<sup>13,15,16</sup> A paediatric case report detailed partial recovery of SNHL following a course of prednisolone.<sup>14</sup>

The diagnosis depends on imaging, but confusion may arise as early imaging findings may appear similar to inflammatory disease. Computed tomography and MRI are useful in demonstrating anatomical detail in the involved bone and soft tissues. On CT, lytic destruction is common, with irregular margins, especially after treatment. Enhancement within the lesion may be homogeneous or may occur only in the periphery.<sup>17</sup> As seen in the present case, the CT appearance of destructive lesions of the temporal bone may resolve with treatment (Figures 2a and 3b). On MR imaging, similar enhancement may be seen, and additional information may be gained about marrow and

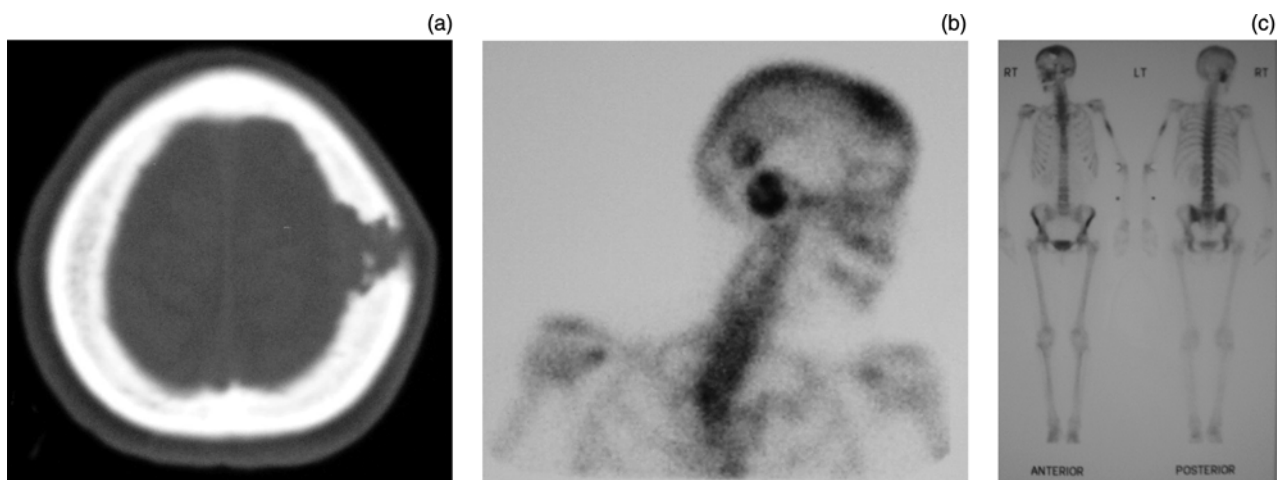

FIG. 1

(a) Axial computed tomography scan showing lytic left parietal bone lesion. This had a bevelled edge and was felt to be a typical Langerhans' cell histiocytosis lesion. (b), (c) Skeletal scintigraphy demonstrating increased uptake of Tc<sup>99m</sup> methylene-diphosphonate (MDP) in the left parietal bone, and also in the right temporal bone and left humerus.



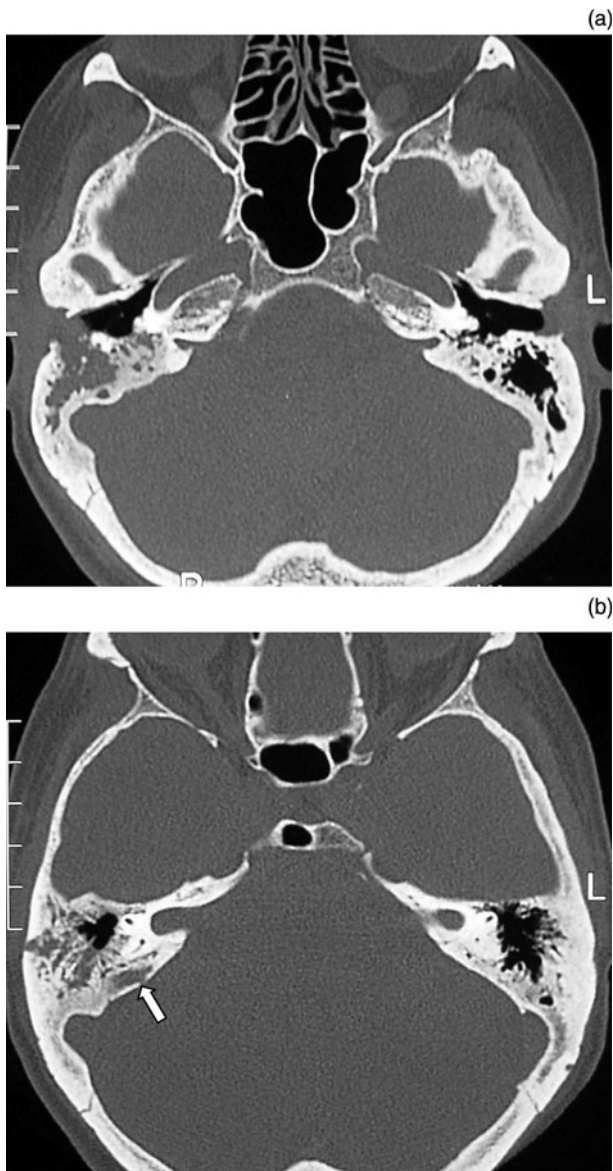

FIG. 2

(a) Axial, high resolution computed tomography scan of the temporal bones, demonstrating a lytic lesion centred on the posterior aspect of the right external auditory meatus and the mastoid air cells, with a soft tissue mass in the canal. (b) A second lesion is seen posterior to the right lateral semicircular canal (arrow). At this stage, there is no erosion into this structure.

soft tissue involvement.<sup>18</sup> The MRI appearance, however, is not specific. Bone scintigraphy at diagnosis and on follow up usually reveals the sites of active disease, especially when the involvement is polyostotic, but this imaging modality does not have sufficient resolution within the temporal bone to demonstrate the exact anatomical relations to the complex structures contained within the temporal bone.

Treatment options for Langerhans' cell histiocytosis include watchful waiting, surgery, radiotherapy, and local and systemic chemotherapy. Treatments for severe cases with end-organ damage have included liver, lung and allogeneic bone marrow transplantation.<sup>9</sup>

Radiotherapy is one treatment option, with a dosage of 5–20 Gy for osseous lesions advocated.<sup>8</sup> In a series of

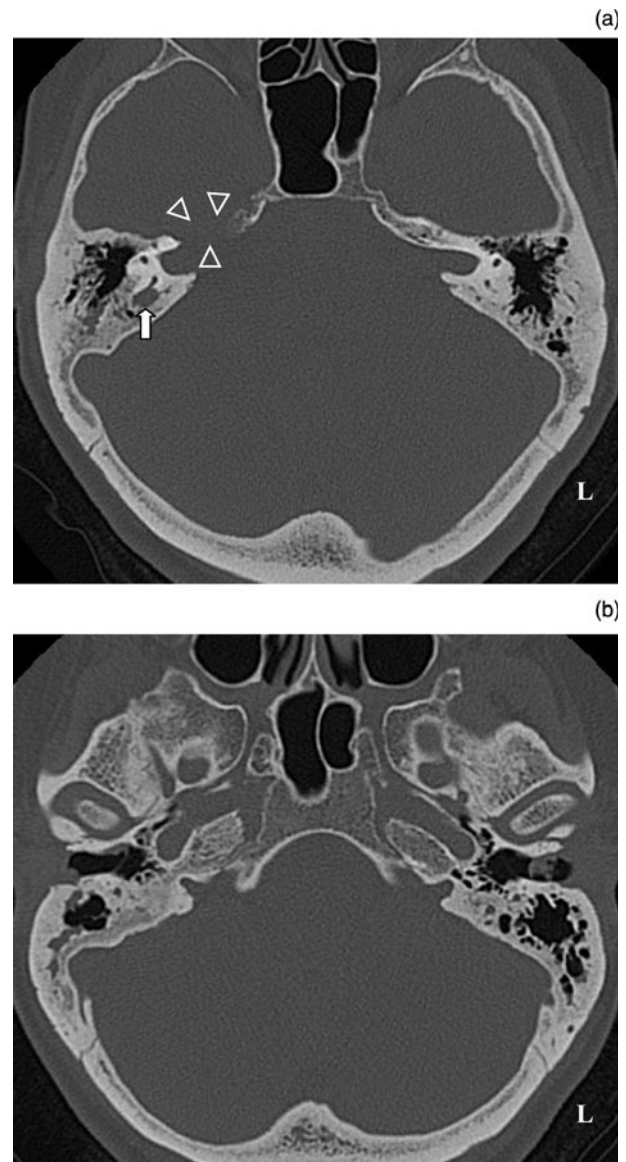

FIG. 3

(a) Axial, high resolution temporal bone computed tomography scan, demonstrating a new lesion in a similar location to the lesion shown in Figure 2(b), but this time causing erosion of the right lateral semicircular canal (solid arrow). A further new lesion of the right petrous apex is also seen (hollow arrowheads). (b) The lesion centred on the posterior aspect of the right external auditory meatus is seen to have resolved.

63 patients treated with radiotherapy, local disease control was achieved in 82 per cent (median follow up was 44 months), as compared with 64 per cent disease control following chemotherapy (results from literature review).<sup>19</sup> The dosage used was 3–50 Gy (median 12 Gy), and some of the patients also received surgery or chemotherapy.

Treatment of temporal bone lesions remains controversial. Surgery is required to make a histological diagnosis in cases of temporal bone Langerhans' cell histiocytosis, but does not clearly improve outcome. A recent report of three adults with labyrinthine involvement found that extensive surgery of temporal bone lesions improved conductive but not sensorineural hearing loss.<sup>13</sup> Extensive surgery such as mastoidectomy in cases of temporal bone

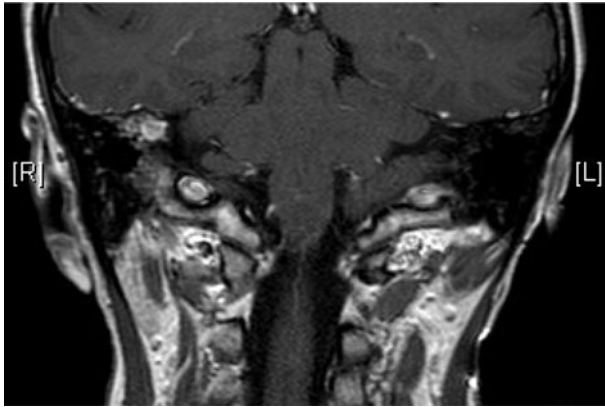

FIG. 4

Post-gadolinium, enhanced, coronal, T1 magnetic resonance image, showing enhancement of the right otic capsule lesion seen on computed tomography.

Langerhans' cell histiocytosis has been shown to have a higher rate of complications, including conductive and sensorineural hearing loss, post-auricular fistula, and transient facial nerve palsy, compared with a conservative approach including a combination of watchful waiting, polypectomy, intralesional steroids, systemic chemotherapy and radiotherapy (10 Gy).<sup>10</sup> Other authors have also reported good local disease control with low-dose radiotherapy.<sup>12,20</sup> In the present case, in which SNHL did not respond to steroids, we found that prompt treatment with radiotherapy to the affected temporal bone salvaged hearing.

- **Langerhans' cell histiocytosis is a rare, multisystemic disease that often affects the skull, including the temporal bone**
- **Hearing loss in Langerhans' cell histiocytosis is usually conductive but may be sensorineural**
- **Treatment options include intralesional steroids, systemic steroids, systemic chemotherapy, radiotherapy and surgical curettage**
- **Surgery is advocated mainly for biopsy of involved tissue to minimise complications**
- **In the presented case, low-dose radiotherapy appeared to result in significant improvement in sensorineural hearing loss (SNHL) secondary to temporal bone Langerhans' cell histiocytosis**
- **Osseous Langerhans' cell histiocytosis of the temporal bone may completely resolve radiologically, without improvement in SNHL**

#### Acknowledgement

We thank Dr Susan Blaser, Neuro-radiologist, Hospital for Sick Children, Toronto, and Dr Pieter Pretorius, Neuro-radiologist, John Radcliffe Hospital, Oxford, for their advice.

#### References

- 1 Langerhans P. On the nerves of human skin [in German]. *Virchows Arch Pathol Anat Physiol Klin Med* 1868;**44**: 325–37
- 2 Lichtenstein L. Histiocytosis X. Integration of eosinophilic granuloma of bone, "Letter-Siwe disease" and "Schuller-Christian disease" as related manifestations of a single nosologic entity. *AMA Arch Pathol* 1953;**56**:84–102

- 3 Chu T, D'Angio GJ, Favara B, Ladisch S, Nesbit M, Pritchard J. The Writing Group of the Histiocyte Society. Histiocytic syndromes in children. *Lancet* 1987;**i**:208–9
- 4 Arico M, Girschikofsky M, Genereau T, Klersy C, McClain K, Grois N *et al*. Langerhans cell histiocytosis in adults. Report from the International Registry of the Histiocyte Society. *Eur J Cancer* 2003;**39**:2341–8
- 5 Broadbent V, Davies EG, Heaf D, Pincott JR, Pritchard J, Levinsky RJ *et al*. Spontaneous remission of multi-system histiocytosis X. *Lancet* 1984;**i**:253–4
- 6 Vassallo R, Ryu JH, Colby TV, Hartman T, Limper AH. Pulmonary Langerhans'-cell histiocytosis. *N Engl J Med* 2000;**342**:1969–78
- 7 Willman CL, Busque L, Griffith BB, Favara BE, McClain KL, Duncan MH *et al*. Langerhans'-cell histiocytosis (histiocytosis X) – a clonal proliferative disease. *N Engl J Med* 1994;**331**:154–60
- 8 Howarth DM, Gilchrist GS, Mullan BP, Wiseman GA, Edmonson JH, Schomberg PJ. Langerhans cell histiocytosis: diagnosis, natural history, management, and outcome. *Cancer* 1999;**85**:2278–90
- 9 Stocksclaeder M, Sucker C. Adult Langerhans cell histiocytosis. *Eur J Haematol* 2006;**76**:363–8
- 10 Irving RM, Broadbent V, Jones NS. Langerhans' cell histiocytosis in childhood: management of head and neck manifestations. *Laryngoscope* 1994;**104**:64–70
- 11 Cunningham MJ, Curtin HD, Jaffe R, Stool SE. Otologic manifestations of Langerhans' cell histiocytosis. *Arch Otolaryngol Head Neck Surg* 1989;**115**:807–13
- 12 McCaffrey TV, McDonald TJ. Histiocytosis X of the ear and temporal bone: review of 22 cases. *Laryngoscope* 1979;**89**:1735–42
- 13 Mosnier I, Rondini-Gilli E, Crosara PTB, Belmatoug N, Gyna-Corse F, Cazals-Hatem D *et al*. Langerhans' cell histiocytosis of the labyrinth in adults. *Otol Neurotol* 2004;**25**: 27–32
- 14 Nanduri VR, Pritchard J, Chong WK, Phelps PD, Sirimanna K, Bailey CM. Labyrinthine involvement in Langerhans' cell histiocytosis. *Int J Pediatr Otorhinolaryngol* 1998;**46**:109–15
- 15 Hore I, Mitchell RB, Radcliffe G, Quiney R, Walker T. Langerhans' cell histiocytosis – a rare cause of sudden onset unilateral sensorineural hearing loss. *J Laryngol Otol* 1999;**113**:1098–100
- 16 Bauer PW, MacDonald CB, Domanowski GF, Fuleihan NS. Pathologic quiz case 2: Langerhans cell histiocytosis (LCH) of the temporal bone. *Arch Otolaryngol Head Neck Surg* 1998;**124**:1395–7
- 17 Cunningham MJ, Curtin HD, Butkiewicz BL. Histiocytosis X of the temporal bone: CT findings. *J Comput Assist Tomogr* 1988;**12**:70–4
- 18 Bonafe A, Joomye H, Jaeger P, Fraysse B, Manelfe C. Histiocytosis X of the petrous bone in the adult: MRI. *Neuroradiology* 1994;**36**:330–3
- 19 Seegenschmiedt HM, Micke O, Olschewski T, Bruns F, Heyd R, Schaefer U *et al*. Radiotherapy is effective in symptomatic Langerhans cell histiocytosis (LCH): long-term results of a multicenter study in 63 patients. *Int J Radiat Oncol Biol Phys* 2003;**57**(suppl 2):S251
- 20 Anonsen CK, Donaldson SS. Langerhans' cell histiocytosis of the head and neck. *Laryngoscope* 1987;**97**:537–42

Address for correspondence:

Dr J K Zlodre,  
Department of Otorhinolaryngology,  
John Radcliffe Hospital,  
Oxford OX3 9DU, UK.

E-mail: jakov.zlodre@gmail.com

Dr J K Zlodre takes responsibility for the integrity of the content of the paper.

Competing interests: None declared