

Truncus arteriosus with retrograde aortic flow: a unique case

Matthew A. Solomon , Bijoy Thattaliyath and Ravi Ashwath

Department of Pediatric Cardiology, Stead Family Children's Hospital, University of Iowa, Iowa City, IA, USA

Brief Report

Cite this article: Solomon MA, Thattaliyath B, and Ashwath R (2020) Truncus arteriosus with retrograde aortic flow: a unique case. *Cardiology in the Young* 30: 284–286. doi: [10.1017/S1047951119003275](https://doi.org/10.1017/S1047951119003275)

Received: 31 August 2019
Revised: 10 December 2019
Accepted: 17 December 2019
First published online: 14 January 2020

Keywords:

Truncus arteriosus; retrograde aortic flow; retrograde blood flow; valve dysplasia; aortic hypoplasia

Author for correspondence:

R. Ashwath, Pediatric Cardiology, Stead Family Children's Hospital, University of Iowa, 200 Hawkins Dr, Iowa City, IA 52242, USA.
Tel: +1-319-356-3537; Fax: +1-319-384-6955;
E-mail: ravi-ashwath@uiowa.edu

Abstract

Truncus arteriosus is a rare cyanotic congenital heart defect that involves septation failure of the heart's main arterial outflow tract. Varying morphologies of the truncal valve and aorta have been reported; however, the ascending aorta is typically supplied via anterograde blood flow through the truncal valve. We present the first reported case of neonatal truncus arteriosus with the ascending aorta being supplied entirely by retrograde flow.

Background

Truncus arteriosus is characterised by a single great artery giving rise to the ascending aorta, pulmonary arteries, and coronary arteries. Truncus arteriosus accounts for approximately 0.7% of all congenital heart lesions with approximately 300 cases occurring in the United States annually.¹ Truncus arteriosus is further classified using the Van Praagh and Collette and Edwards classification systems.^{2,3} Various rare aortic anomalies associated with truncus arteriosus have been described; however, no cases of retrograde-dependent aortic flow were documented in our literature review.

Case presentation

A fetal echo was performed at 23 weeks gestation due to suspected fetal heart disease on screening obstetric ultrasound. The fetal echocardiogram showed hypoplastic ascending and transverse aortic arch, membranous ventricular septal defect, and the dysplastic valve thought to be the pulmonary valve with main pulmonary artery dilation. There was no obvious flow seen through the ascending aorta.

The infant was delivered at 39 weeks via vaginal delivery with a birth weight of 3205 grams. Vitals signs included a blood pressure of 68/35 and oxygen saturation ranging from 75 to 90%. Prostaglandin E1 was initiated based on fetal findings. A postnatal echocardiogram revealed situs solitus, D-loop, atrioventricular concordance, and right ventricular hypertrophy. Additionally, there was a single arterial trunk arising from both ventricles with a non-restrictive sub-aortic ventricular septal defect and a large patent ductus arteriosus with bidirectional shunting. The truncal valve appeared significantly dysplastic with severe stenosis, leading to preferential streaming into the main pulmonary artery. The peak instantaneous pressure gradient across the truncal valve was 84 mmHg with a mean gradient of 43 mmHg. There was trivial truncal valve regurgitation. There was a left aortic arch with mild hypoplasia of the ascending aorta and a transverse arch supplied exclusively via retrograde filling through the patent ductus arteriosus (Fig 1).

Due to the abnormal constellation of findings on echocardiography, a gated cardiac CT angiogram was performed which confirmed the findings of the echocardiography including the potential development of aortic coarctation once the duct closed (Fig 2). The effective orifice of the dysplastic truncal valve measured 1.1 cm². The findings were consistent with type A1 truncus arteriosus with hypoplastic ascending and transverse aortic arch. On day of life four, the patient underwent complete repair of the truncus arteriosus including ventricular septal defect closure with bovine pericardial patch, truncal valvotomy, aortic arch reconstruction with a large homograft patch, ligation, and resection of the patent ductus arteriosus and placement of an 11-mm right ventricle to pulmonary artery homograft. Intraoperatively, the truncal valve was bicuspid and dysplastic with an incomplete commissure. The post-procedural transesophageal echocardiogram revealed an 8-mmHg gradient across the truncal valve without significant valve regurgitation. Post-operatively, the patient has been recovering well.

Discussion

The process of pulmonary and aortic septation in embryogenesis is known to be mediated via neural crest cell migration to the pharyngeal arches, developing aortic arches and outflow tract of the developing heart.⁴ Lack of neural crest cell migration to these areas is known to lead to

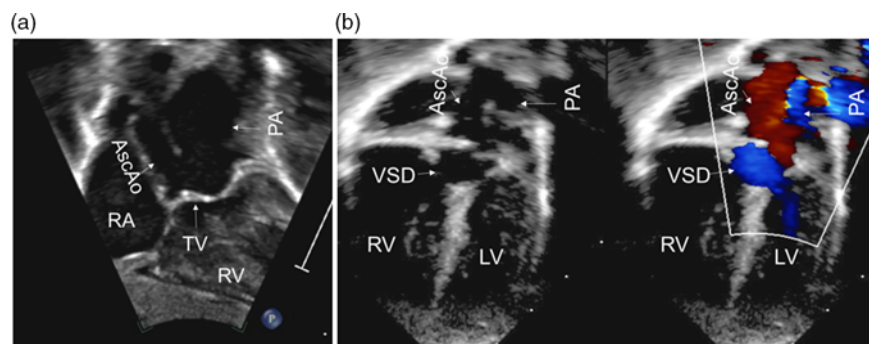

Figure 1. Subcostal coronal view (a) showing the anatomy of the TA. Apical color Doppler view (b) showing the antegrade flow through the PA (blue color) and retrograde flow in the AscAo (red color). AscAo=ascending aorta; LV=left ventricle; PA=pulmonary artery; RA=right atrium; RV=right ventricle; TV=truncal valve; VSD=ventricular septal defect.

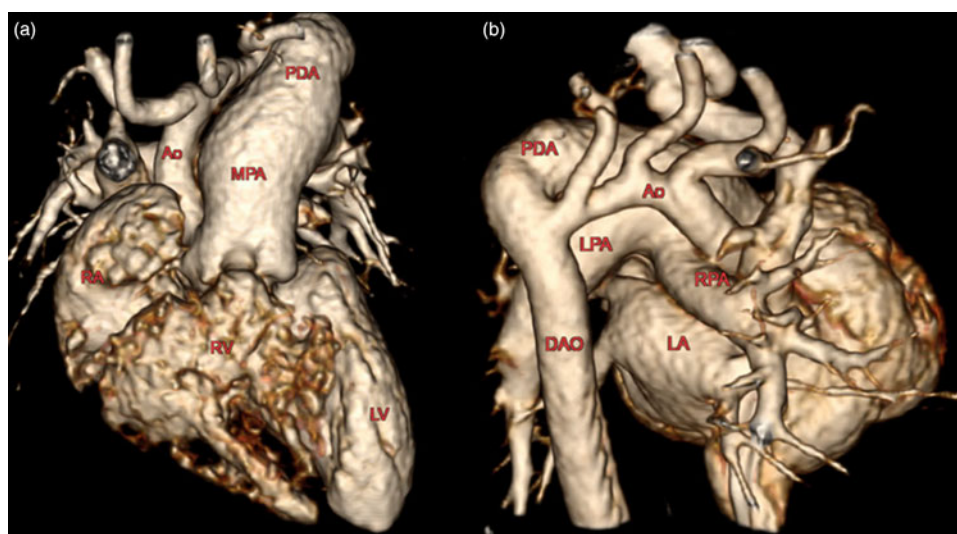

Figure 2. Anterior (a) and posterior (b) view of the cardiac CT angiogram showing the hypoplastic aortic arch, MPA and large PDA. Ao=Aorta; DAO=Descending aorta; LA=left atrium; LPA=left pulmonary artery; MPA=main pulmonary artery; PDA=patent ductus arteriosus; RPA=right pulmonary artery.

defects such as truncus arteriosus and aortic arch abnormalities.⁴ The relationship of the aortic arch (fourth pharyngeal arch) and ductus arteriosus (sixth pharyngeal arch) development in hearts with truncus arteriosus is inversely proportional.⁵ This relationship is present in our case. It is likely that the abnormal development of the primitive arches due to improper neural crest cell migration during cardiogenesis may have led to the pharyngeal arch inequality seen in this case.

Various aortic arch anomalies and haemodynamic flow patterns have been associated with truncus arteriosus. These anatomical variants range from benign right-sided arches (~30%) to severe interrupted arches (10–15%).^{6,7} Interrupted arches require a patent ductus arteriosus in order to provide blood supply to the descending aortic arch. Although the arch was not interrupted in our case, a patent ductus arteriosus was still required in order to provide flow to the hypoplastic ascending and transverse arch. More rarely, truncus arteriosus may also be associated with a double aortic arch where flow is bidirectionally split into two aortic arches, although it may favour one side over the other depending on resistance.⁸ These aortic anomalies all have variation in haemodynamic flow patterns; however, they are all described as having antegrade flow supplying the aorta.

In the absence of aortic and pulmonary anomalies, the presence of a patent ductus arteriosus associated with truncus arteriosus is rare and only reported in approximately 2% of cases.⁹

Interestingly, there has been a report of truncus arteriosus with pulmonary atresia forming retrograde flow through the ductus arteriosus which then supplied the downstream pulmonary circulation.¹⁰ This is a similar compensatory flow pattern as the one in our case. It is certainly possible that the absence of in utero antegrade aortic flow through the dysplastic truncal valve resulted in a large patent ductus arteriosus which supplied the ascending aorta in a retrograde manner.

The truncal valve is described as being bicuspid (7%), tricuspid (68%), or quadricuspid (25%), although occasionally more than four leaflets have also been reported.² Severe valvular dysplasia has been described as being more common in cases with two or four leaflets than those with three.⁷ Our patient had a bicuspid dysplastic valve with incomplete commissure. We believe that the incomplete valve commissure in our case led to occlusion of flow through the truncal valve and subsequent preferential flow through the main pulmonary artery.

Conclusion

This fascinating case of retrograde aortic flow in truncus arteriosus has never been previously reported. Identifying variations in truncus arteriosus such as this is important in guiding both medical management and surgical planning. Valve dysplasia as described in this case should also entertain those of other potentially affected

diagnoses including aortic atresia and ventricular septal defects with dysplastic pulmonary valves. Complimentary imaging modalities such as cardiac CT and MRI can aid in characterising these rare cases for optimal diagnosis and management.

Financial Support. This research received no specific grant from any funding agency, commercial or not-for-profit sectors.

Conflict of Interest. None.

References

1. Parker SE, Mai CT, Canfield MA, et al. Updated national birth prevalence estimates for selected birth defects in the United States, 2004–2006. National Birth Defects Prevention Network. *Birth Defects Res A Clin Mol Teratol* 2010; 88: 1008–1016.
2. Van Praagh R, Van Praagh S. The anatomy of common aorticopulmonary trunk (truncus arteriosus communis) and its embryologic implications. A study of 57 necropsy cases. *Am J Cardiol* 1965; 16: 406–425.
3. Collett RW, Edwards JE. Persistent truncus arteriosus; a classification according to anatomic types. *Surg Clin North Am* 1949; 29: 1245–1269.
4. Collins-Nakai R, McLaughlin P. How congenital heart disease originates in fetal life. *Cardiol Clin* 2002; 20: 367–383.
5. Calder L, Van Praagh RV, Van Praagh S, et al. Clinical, angiocardiographic, and pathologic findings in 100 patients. *Am Heart J* 1976; 2: 23–38.
6. Konstantinov IE, Karamlou T, Blackstone EH, et al. Truncus arteriosus associated with interrupted aortic arch in 50 neonates: a congenital heart surgeons society study. *Ann Thorac Surg* 2006; 81: 214–222.
7. Butto F, Lucas RV, Edwards JE. Persistent truncus arteriosus: pathologic anatomy in 54 cases. *Pediatric Cardiol* 1986; 7: 95–101.
8. Alboliras ET, Lombardo S, Antillon JN. Truncus arteriosus with double aortic arch: two-dimensional and color flow Doppler echocardiographic diagnosis. *Am Heart J* 1995; 129: 415–417.
9. Mello DM, McElhinney DB, Parry AJ, Silverman NH, Hanley FL. Truncus arteriosus with patent ductus arteriosus and normal aortic arch. *Annals Thorac Surg* 1997; 64: 1808–1810.
10. Tongsong T, Sirichotiyakul S, Sukpan K, Sittiwangkul R. Prenatal features of a truncus arteriosus with pulmonary atresia and pulmonary circulation derived from the ductus arteriosus. *J Ultrasound Med* 2004; 23: 1221–1224.