

Occurrence, diagnosis and follow-up of canine strongyloidosis in naturally infected shelter dogs

Research Article

Cite this article: Iatta R *et al.* (2019). Occurrence, diagnosis and follow-up of canine strongyloidosis in naturally infected shelter dogs. *Parasitology* **146**, 246–252. <https://doi.org/10.1017/S0031182018001312>

Received: 27 April 2018
Revised: 2 July 2018
Accepted: 2 July 2018
First published online: 30 July 2018

Key words:

Coprology; diagnosis; dogs; molecular biology; serology; *Strongyloides stercoralis*

Author for correspondence:

Domenico Otranto, E-mail: domenico.otranto@uniba.it

Roberta Iatta¹, Dora Buonfrate², Paola Paradies³, Maria Alfonsa Cavalera¹, Antonio Capogna³, Fabrizio Iarussi³, Jan Šlapeta^{1,4}, Giovanni Giorli², Paolo Trerotoli⁵, Zeno Bisoffi^{2,6} and Domenico Otranto¹

¹Dipartimento di Medicina Veterinaria, Università degli Studi di Bari, Valenzano, 70010 Bari, Italy; ²Centre for Tropical Diseases, IRCCS Sacro Cuore Don Calabria Hospital, Negrar, Verona, Italy; ³Dipartimento dell’Emergenza e dei Trapianti di organi, Sezione di Veterinaria, Università degli Studi di Bari, Valenzano, 70010 Bari, Italy; ⁴Sydney School of Veterinary Science, Faculty of Science, University of Sydney, Sydney, NSW, 2006, Australia; ⁵Dipartimento di Scienze Biomediche e Oncologia Umana, Università degli Studi di Bari, 70100 Bari, Italy and ⁶Dipartimento di Diagnostica e Sanità Pubblica, Università degli Studi di Verona, Verona, Italy

Abstract

Strongyloidosis by *Strongyloides stercoralis* is a disease of increasing interest in human and animal medicine. The scientific knowledge on canine strongyloidosis is hindered by the poor diagnostics available. To assess the most sensitive and specific diagnostic method, feces and blood from 100 shelter dogs were screened for *S. stercoralis* by coprological, molecular and serological tests. Thirty-six dogs (36%) scored positive to *S. stercoralis* by coprology (22.3% to Baermann) and/or 30% to real time-polymerase chain reaction (rt-PCR). According to two composite reference standards (CRS) based on all coprological methods and rt-PCR (first CRS) or in combination with serology (second CRS), the most sensitive test was IFAT (93.8%; CI 82.8–98.7), followed by rt-PCR (80.6%; 95% CI 64–91.8) and Baermann (60.6%; 95% CI 42.1–77.1). The inconsistent shedding of L1 during the 4-week follow-up in infected dogs suggests the importance of multiple faecal collections for a reliable diagnosis. A combination of serological and coprological tests is recommended for the surveillance and diagnosis of *S. stercoralis* infection in dogs.

Introduction

Strongyloidosis by *Strongyloides stercoralis* (Rhabditida: Strongyloididae) is a parasitic disease of humans and dogs, which may bear the brunt of this parasitosis (Nutman, 2017; Thamsborg *et al.*, 2017). The infection is typical of, but not exclusive for, tropical and subtropical areas where the environmental conditions favour the free-living phase of this nematode (Ferreira-Júnior *et al.*, 2006; Martins *et al.*, 2012; Bisoffi *et al.*, 2013; Schär *et al.*, 2013; Thamsborg *et al.*, 2017). The adult nematodes have a complex, rather unique, life cycle consisting of parasitic female worms residing in the host small intestine reproducing *via* parthenogenesis, and free-living male and female in the environment, reproducing sexually (Viney, 2017). In the host the new-born larvae are shed through feces and may cause a systemic migration (auto-infective cycle), allowing the parasite to persist in healthy individuals or to disseminate in chronically infected and immunocompromised hosts (Schär *et al.*, 2013; Buonfrate *et al.*, 2015). Evidence for zoonotic transmission suggests that dogs may play a role as reservoirs of the parasite to humans mainly in poor socioeconomic context with low hygiene standards (Jaleta *et al.*, 2017; Thamsborg *et al.*, 2017).

Despite the increased attention for human strongyloidosis in developed and less developed countries (Schär *et al.*, 2014; Anselmi *et al.*, 2015; Cabezas-Fernández *et al.*, 2015; Buonfrate *et al.*, 2016), data on the epidemiology of canine infection is restricted to tropical and subtropical geographical areas, such as Brazil and Cambodia (Gonçalves *et al.*, 2007; Schär *et al.*, 2014; Jaleta *et al.*, 2017). In Europe, canine strongyloidosis has been reported in Germany (Epe *et al.*, 1993), Finland (Dillard *et al.*, 2007), Greece (Papazahariadou *et al.*, 2007), France (Cervone *et al.*, 2016) and Italy (Paradies *et al.*, 2017). The medical and veterinarian relevance of this parasite has probably been largely underestimated due to the difficulty of diagnosis. Indeed, one of the major limitations in the assessment of this infection in dogs is represented by the diagnostic procedures for the detection of *S. stercoralis* (Buonfrate *et al.*, 2017a).

Proper diagnostic tools are pivotal to identify infected individuals and to evaluate the prevalence of the infection amongst host populations. Though some serological (i.e. immunofluorescence antibody test (IFAT), enzyme-linked immunosorbent assay (ELISA)) and molecular tests (i.e. real time-polymerase chain reaction (rt-PCR)) have been employed for the diagnosis in dogs (Ferreira-Júnior *et al.*, 2006; Buonfrate *et al.*, 2017a, 2018), the detection of the parasites by Baermann method remains the most common technique. Nonetheless, the latter tool is characterized by a low sensitivity and requires multiple testing to unequivocally rule out the presence of larvae in faecal samples (Bisoffi *et al.*, 2014; Buonfrate *et al.*, 2015). Again, the comparison of the

accuracy of serological, molecular and coprological tests for *S. stercoralis* diagnosis in dogs has never been conducted. This study assessed the occurrence of *S. stercoralis* infection in shelter dogs by comparing the sensitivity and specificity of serological, coprological and molecular methods and the larval shedding by weekly examination of feces in a cohort of infected dogs.

Materials and methods

Study design

From April to September 2017, feces and blood samples were collected from 100 dogs living in a shelter in the province of Bari (41°04'47"N, 16°55'17"E, Apulia region, Italy) where cases of *S. stercoralis* infection were described (Paradies *et al.*, 2017). The municipal shelter is divided into two main areas (i.e. A1 and A2), formed by 6 and 10 units, respectively. Each unit is composed of wire mesh cages (approximately 3 × 3 m²), housing about 800 dogs according to their gender and existing hierarchies within each group. Stool and blood from healthy animals or with clinical signs (i.e. diarrhoea, weight loss, reduced appetite) were sampled directly from the rectal ampulla and from the cephalic vein, respectively. Additionally, from dogs scored positive to *S. stercoralis* at least at one coprological technique, faecal samples were weekly collected for 1 month and analysed by parasitological and molecular tests. The enrolled dogs were not treated with any anthelmintic drugs at least over the month prior to sample collection. Animals were grouped according to their age in younger and elder than 7-years-old. Dogs with severe health condition were treated with ivermectin 200 µg kg⁻¹/sid/os for 2 consecutive days as reported for human strongyloidosis (Bisoffi *et al.*, 2011).

Faecal examination

The coprological diagnosis of *S. stercoralis* infection was performed through direct microscopy, Baermann and culturing technique. For the Baermann examination, 5 g of feces were analysed and any recovered larvae were identified according to their morphology (Little, 1966) and molecularly processed through partial cytochrome *c* oxidase subunit 1 (*cox1*) gene amplification and sequencing (see Hasegawa *et al.*, 2010). The Koga agar plate test (Koga *et al.*, 1991) was performed by plating 2 g of fresh stool on the agar plate and observed the live larvae and adult worms at the microscope after incubation at 27 ± 2 °C for 2 days. In addition, faecal flotation was performed on 2 g of feces to diagnose other helminthic infections. Presence of *Trichomonas foetus* was evaluated microscopically, followed by DNA isolation and amplification of marker genes to rule out other trichomonads and confirm the genotype identity as previously described by Šlapeta *et al.* (2010, 2012).

Complete blood count (CBC)

The CBC was performed by using the ADVIA® 2120 SIEMENS analyser (Siemens Healthineers, Italy) and supported by blood smear evaluation. Dogs with 1.2–1.8 × 10³ eosinophils µL⁻¹ at CBC were considered affected by mild eosinophilia, while severe eosinophilia was documented by >1.8 × 10³ eosinophils µL⁻¹.

Molecular assay

For DNA extraction, 200 mg of feces were suspended in 200 µL of phosphate-buffered saline containing 2% polyvinylpyrrolidone (Sigma-Aldrich) and frozen overnight at –20 °C until the extraction. After thawing, 2 µL of a 1:1000 dilution of Phocin Herpes Virus type-1 (PhHV-1) with C_q = 18, was added to each sample

to serve as an internal control (the virus stock was kindly provided by Dr Pas S., ErasmusMC, Department of Virology, Rotterdam). Subsequently, the samples were boiled and extracted using MagnaPureLC.2 instrument (Roche Diagnostics), following the protocol DNA I Blood Cells High performance II, using the DNA isolation kit I (Roche Diagnostics). DNA samples were stored at –20 °C until further rt-PCR analysis. The real-time assay was performed as described by Verweij *et al.* (2009). The small-subunit rRNA gene sequence was chosen as an amplification target and primers and probes synthesized by MWG Biotech S.r.l. (Ebersberg, Germany). Amplification reaction was performed in a volume of 25 µL; the PCR cycle protocol consists of 3 min at 95 °C followed by 40 cycles of 15 s at 95 °C and 30 s at 60 °C and 30 s at 72 °C. Appropriate positive and negative controls were included in all the experiments. As a control for PCR inhibitors and amplification quality, the PhHV-1 control DNA was amplified with the appropriate primers/probe mix (see Verweij *et al.*, 2009) in the same reaction in a multiplex PCR. The reactions, detection and data analysis were performed with the CFX96 detection system (Bio-Rad Laboratories, Milano, Italy).

Serological assays

The ELISA is a commercial kit (Bordier, Affinity Products, Switzerland) based on somatic antigens from *Strongyloides ratti* larvae. The results were expressed in optical density (OD) considering as positive an OD of the tested sample higher than that of the positive control. The OD of the positive control could change among runs, hence a result expressed as a normalized ratio was preferable for study purpose, so that the results of the tests conducted in different runs were comparable. Positive tests were defined by OD values ≥1 (normalized ratio). The IFAT is an in-house technique based on somatic antigens from *S. stercoralis* larvae (obtained by stools of infected donors placed in agar plate culture) as previously described by Boscolo *et al.* (2007). Samples were scored as positive when an antibody titre ≥1:20 was detected.

Statistical analysis

The accuracy of the diagnostic methods was assessed against a panel of true positives defined as the samples positive at any coprological techniques and/or rt-PCR. However, this method has a low sensitivity of coprological techniques, entailing the risk of misclassification of samples, in particular, an exceeding proportion of samples might be erroneously classified as negative. Hence, a composite reference standard (CRS) was also used, as a statistical method suggested in absence of a diagnostic gold standard (Rutjes *et al.*, 2007). The CRS permits to classify the samples as negative/positive according to the combination of the results of different tests. Here, for this purpose, for the CRS, true positives were defined as samples positive either to coprological methods (i.e. Baermann, direct smear and culture) and/or rt-PCR (first CRS) and to any faecal method and/or positive to both serological tests (second CRS).

The agreement between the different diagnostic tests alone or in combination was measured through Cohen's κ (Cohen, 1960). Test sensitivity was calculated as the proportion of positive results over all positive samples, for both reference methods. Uncertainty was quantified with the 95% confidence interval. The corresponding receiver operating characteristic (ROC) curves were plotted for IFAT serology. Prevalence of the infection in the study population was calculated as the proportion of dogs diagnosed with *S. stercoralis* infection over all dogs screened. All analyses were done in R, version 3.4.0 (R Core Team, 2017) and Stata S.E. 14.0.

The association between *S. stercoralis* infection and dog data (i.e. location, gender, age, clinical signs and eosinophilia) was

Table 1. Estimates of diagnostic accuracy of several techniques for the diagnosis of *Strongyloides stercoralis* infection in 100 dogs

Diagnostic test	Faecal CRS ^a		Faecal + Serological CRS ^b	
	Sensitivity (95% CI)	Specificity (95% CI)	Sensitivity (95% CI)	Specificity (95% CI)
IFAT	91.2% (76.3–98.1)	46.9% (34.3–59.8)	93.8% (82.8–98.7)	60.0% (45.2–73.6)
ELISA	44.1% (27.2–62.1)	76.6% (64.3–86.3)	60.4% (45.3–74.2)	98.0% (89.4–99.9)
Baermann	60.6% (42.1–77.1)	100% (93.0–100)	44.4% (29.6–60.0)	100% (91.0–100)
rt-PCR	80.6% (64.0–91.8)	100% (94.3–100)	58.0% (43.2–71.8)	100% (92.7–100)

CRS, composite reference standard; rt-PCR (real time polymerase chain reaction).

^aSample is considered as true positive if positive to any of the following method: Baermann, direct smear, culture, rt-PCR.

^bSample is considered as true positive if positive to any faecal method or positive to both ELISA and IFAT.

investigated using a logistic regression model. The statistical significance of the model was assessed by χ^2 statistic and *P* value. The odds ratio of *S. stercoralis* infection, as defined by CRS, was calculated for each level of the categorical variables. The association between infection by *S. stercoralis* and other intestinal parasites was evaluated by χ^2 test. The percentage of co-infection with other intestinal parasites compared with dogs positive and negative to *S. stercoralis* (as defined by CRS) was evaluated by Fisher exact test with permutational adjustment of *P* values. The same analysis was performed to compare the occurrence of symptomatic dogs. Logistic regression was performed with MedCalc Statistical Software version 18, adjustment of *P* values was performed with the PROC MULTTEST of the software SAS V9.4 for a personal computer.

Results

Of the 100 dogs sampled (i.e. 51 females and 49 males) 69% were younger and 31% older than 7-years-old. Thirty-six dogs (36%) scored positive to *S. stercoralis* at coprological methods and/or rt-PCR, with 22.3% (19 of 85) animals positive to Baermann, 6.9% (3 of 43) to Koga agar culture, 4% to the smear (*n* = 100) and 30% by rt-PCR (*n* = 100). Feces of 15 animals were not examined by Baermann because of the small amount (<5 g). The agreement between the two tests was assessed by Cohen's κ and resulted fair: 0.40 (95% CI 0.19–0.62). The morphological identification of *S. stercoralis* collected by Baermann was confirmed by the molecular analysis by the sequencing of the partial *cox1* gene, which showed 100% nucleotide identity with a free-living adult of *S. stercoralis* (GenBank accession n. AJ558163). The infection intensity was evaluated by the Baermann method and a mean of three *S. strongyloides* larvae per gram of feces was recorded.

Sensitivity and specificity of each diagnostic method is reported in Table 1. According to the CRS2, the most sensitive test was IFAT (93.8%; 82.8–98.7), while the most specific the Baermann (100; CI 91–100) and rt-PCR (100%; CI 92.7–100). When the second CRS was considered (hence the results of serology was added into the analysis), 11 positive cases were further identified and the overall prevalence of infected dogs raised to 56%. All but one case resulting positive to ELISA (*n* = 30) were also positive to IFAT, which identified further 36 positive samples. The two CRSs showed substantial agreement: 0.72 (95% CI: 0.59–0.85). The ROC curves were plotted for IFAT and they showed an upward trend with specificity for increasing titres, reaching values of around 98% for titres $\geq 1:320$, when the calculation was assessed against either the first CRS or the second CRS (Fig. 1a and b).

Of the 20 dogs positive to *S. stercoralis* at least at one faecal examination test (19 by Baermann and 1 by direct microscopy) at the baseline (T0), a subset of 17 dogs were studied over a 4-week period (T1–T4) by coprological (i.e. Baermann, direct

microscopy, culture) and rt-PCR to evaluate intermittency of larval shedding (Table 2). Eleven of the 17 dogs were positive at rt-PCR, whereas of the 6 negative, *S. stercoralis* larvae were isolated by Baermann and molecularly identified by conventional PCR and sequencing. Ten (58.8%) out of the 17 dogs scored negative at the Baermann at either T3 and/or T4, though rt-PCR confirmed the parasitological results in only five animals (3 of which were already negative at T0) (Table 2). Only two dogs of the above 10 animals, were treated with ivermectin per os soon after the diagnosis because of their severe health conditions. Out of the 17 Baermann positive dogs at T0, 12 were retested four times (T1–T4) showing repeated positive result by Baermann and/or rt-PCR in 50–75% (6–9 dogs), whereas 6 dogs had at least one Baermann test negative before returning positive again (Table 2). Ten dogs rt-PCR positive at T0 were retested four times (T1–T4) with repeated positive result in 60–80% (6–8 dogs) and 5 dogs had at least one test negative before returning positive result again (Table 2).

The risk of *S. stercoralis* infection in dogs was not significantly associated to any of the two areas of the shelter (A1 vs A2: OR = 0.61, 95% CI 0.26–1.4, *P* = 0.2491). The units of each areas of the shelter had no any role in determining risk of *S. stercoralis* infection neither according to A1 (χ^2 = 3.701, df = 5, *P* = 0.5931) nor to A2 (χ^2 = 6.116, df = 9, *P* = 0.7283). Dogs elder than 7 years were not related to higher risk of *S. stercoralis* infection than the younger (OR = 1.27, 95% CI 0.52–3.13, *P* = 0.6017). Same result was observed for gender, in particular, the risk of female respect to male dogs was OR = 0.44 (95% CI 0.19–1.02) and was not statistically significant (*P* = 0.052). Eosinophilia, analysed as continuous variable, was not related to higher risk of *S. stercoralis* infection (OR = 0.99, 95% CI 0.99–1, *P* = 0.6529).

Of the 36 dogs positive to *S. stercoralis* at coprological methods and/or rt-PCR, 44.4% (16/36) were symptomatic at least at one clinical sign showing no statistical significant difference with the asymptomatic dogs (χ^2 = 0.982, df = 1, *P* = 0.0986). In dogs infected by *S. stercoralis*, cachexia and/or weight loss are the most common clinical signs (47.2%, 17/36), followed by diarrhoea (13.9%, 5/36). Diarrhoea and weight loss were present in 8.3% dogs (3/36), while diarrhoea and colitis in only one dog (2.7%). In *S. stercoralis* negative dogs, diarrhoea was observed in 10.9% dogs (7/64), cachexia and weight loss in 14.1% (9/64). The differences between the two groups are not statistically significant for any symptom.

Of the 59 samples available for flotation examination, 42 (71.2%) dogs scored positive for at least one species of intestinal parasite. Among dogs infected by *S. stercoralis*, 65.4% (17/26) were co-infected with other intestinal parasites, showing no statistical significance compared with *S. stercoralis* negative dogs (72.7%, 24/33) (χ^2 = 0.364, df = 1, *P* = 0.5465).

Twenty-eight animals (47.4%) were infected by only one species (27.1% *Toxocara canis* and 18.6% *Trichuris vulpis*), while

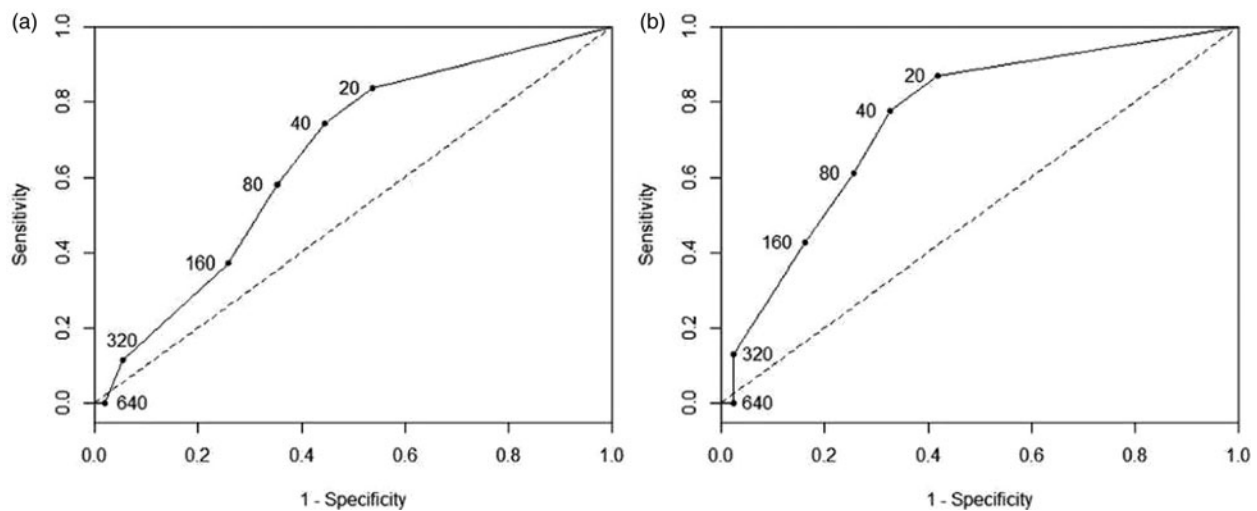

Fig. 1. ROC curves for IFAT assessed against the faecal (a) or faecal and serological CRS (b) composite reference standard.

Table 2. Results of faecal analyses (i.e. Baermann and rt-PCR) in a cohort of 17 infected dogs by weekly (T1–T4) examination for 1 month after *S. stercoralis* diagnosis by parasitological and serological tests (T0)

N dog	T0				T1		T2		T3		T4	
	Baer	rt-PCR	ELISA	IFAT	Baer	rt-PCR	Baer	rt-PCR	Baer	rt-PCR	Baer	rt-PCR
1	+	+	0.93	0	+	–	+	+	–	+	–	+
2	+	+	1.65	1:160	+	+	+	+	+	+	+	+
3	+	+	0.56	1:80	–	+	+	–	+	–	–	+
4 ^a	+	–	0.61	1:320	–	–	–	–	–	–	–	–
5	+	+	0.75	1:160	–	–	–	–	–	–	–	–
6	+	–	0.56	1:80	–	–	–	–	–	–	N/A	N/A
7	+	+	1.51	1:160	+	–	–	+	+	+	+	–
8	+	+	1.46	1:80	+	+	+	+	+	+	+	+
9	+	+	0.17	1:80	+	+	+	+	+	+	–	+
10	+	+	1.3	1:320	+	+	–	–	+	+	–	+
11	+	–	1.55	1:320	–	–	–	–	+	+	+	–
12	+	–	1.16	1:160	–	–	–	–	+	–	N/A	N/A
13	+	–	1.27	1:320	–	+	–	–	–	–	–	–
14	+	+	0	0	–	–	+	+	+	+	+	+
15	+	+	0.37	1:40	–	+	+	+	+	+	+	+
16	+	–	0.93	1:160	N/A	+	+	+	–	–	–	–
17 ^a	+	+	N/A	N/A	+	+	N/A	N/A	N/A	N/A	–	–

^aDogs n 4 and 17 were treated with ivermectin soon after the diagnosis at T0 because of their severe health condition.

14 (23.7%) by two species (Table 3). In dogs infected by *S. stercoralis*, 26.9% (7/26) dogs were co-infected with *T. canis*, followed by *T. vulpis* in 15.4% (4/26). The coinfection of *T. canis* and *T. vulpis* was observed in 19.2% (5/26) of dogs positive to *S. stercoralis*. The differences between *S. stercoralis* infected and non-infected animals are not statistically significant at the Fisher exact test, adjusted for multiplicity. Intestinal parasites were diagnosed in 71.8% and 70% dogs younger and elder than 7-years-old, respectively ($\chi^2 = 0.0204$, $P = 0.8864$) (Table 3). Among gastrointestinal parasites, *Toxocara canis* (49%) and *T. vulpis* (39%) were most frequently identified. *Toxocara canis* was the most common nematode in animals up to 7 years of age (53.8%; $P = 0.946$) while

T. vulpis in dogs elder than 7 years (35.9%; $P = 0.814$). At the direct microscopy, one dog resulted positive to *Tritrichomonas foetus*, typed as ‘feline genotype’ because of ITS rDNA region and eight protein-coding genes matching 100% the ‘feline genotype’ *T. foetus* (GenBank accession numbers MH647728–MH647736).

Discussion

The infection by *S. stercoralis* has been evaluated in a population of shelter dogs by comparing coprological, serological and molecular tests in order to assess their efficiency in diagnosis and monitoring. The occurrence and assessment of prevalence

Table 3. Number (*n*) and percentage (%) of dogs positive for other intestinal parasites at the flotation examinations according to age classes

Parasites	N (%)		TOT (<i>n</i> = 59) (%)
	≤7 years (<i>n</i> = 39)	>7 years (<i>n</i> = 20)	
<i>Toxocara canis</i>	12 (30.7)	4 (20)	16 (27.1)
<i>Trichuris vulpis</i>	6 (15.4)	5 (25)	11 (18.6)
<i>T. canis</i> , <i>T. vulpis</i>	7 (17.9)	4 (20)	11 (18.6)
<i>T. canis</i> , Ancylostomatidae	1 (2.6)		1 (1.7)
<i>T. vulpis</i> , Ancylostomatidae	1 (2.6)		1 (1.7)
<i>T. canis</i> , <i>Cystoisospora</i> spp.	1 (2.6)		1 (1.7)
<i>Tritrichomonas foetus</i>		1 (5)	1 (1.7)
Total	28 (71.8)	14 (70)	42 (71.2)

for canine strongyloidosis still represent a *conundrum*, because of (i) the lack of a gold standard diagnostic technique, (ii) the low parasite burden and (iii) the intermittent larval shedding (Buonfrate et al., 2017a). According to the approach employed, the prevalence of strongyloidosis detected in dog population ranged from 22.3% by coprology (including Baermann, direct microscopy and culture) to 30% by rt-PCR. This data indicate that the infection is endemic in the shelter as it is further confirmed by the higher prevalence recorded by serology (56%) which indicate that more than half of animal population was exposed to the parasite. Prevalence data are higher than those registered by Baermann in owned (i.e. 0.2–0.9%) (Ferreira-Júnior et al., 2006; Gates and Nolan, 2009; Riggio et al., 2013; Paradies et al., 2017) and shelter dogs from Italy, Brazil and the USA (0.6–8.1%) (Gonçalves et al., 2007; Paradies et al., 2017). Such a higher prevalence could be due to the peculiarity of the studied population since such a large number of dogs (i.e. 800) living in a confined environment and with wicker health conditions, are at high risk of infection. Indeed, in studies carried out in different epidemiological contexts the prevalence of strongyloidosis is similar to that recorded in dogs living in villages from Cambodia and Brazil (e.g. 14.9–26.3%) (Martins et al., 2012; Schär et al., 2014). Current data demonstrate that coupling of rt-PCR with Baermann is an optimal approach to detect patent infection and therefore reservoir dogs, although missing diagnoses could occur. Our data show that rt-PCR should be performed at least twice a week apart, while Baermann should be repeated three times to improve the identification of intermittent larval shedding.

In studies where more than one diagnostic method has been used for the diagnosis of *S. stercoralis* the prevalence of the infection recorded by serology was higher in both owned and shelter dogs (20.9–24.3%) than that by Baermann (0.6–0.9%) (Ferreira-Júnior et al., 2006; Gonçalves et al., 2007).

Amongst the parasitological techniques, the Baermann detected the highest number of *S. stercoralis* infected animals (22.3%), followed by culture (6.9%) and direct microscopy (4%), suggesting that the former is the most suitable tool for the diagnosis of strongyloidosis. Nonetheless, rt-PCR successfully diagnosed further positive samples leading to an overall prevalence of 30%.

The prevalence of positive animals herein detected by coprological methods is lower than that recorded in human surveillance studies of populations with high risk of infection such as children community or immigrants with clinical signs or those living in

less developed countries (Glinz et al., 2010; Schär et al., 2014; Cabezas-Ferdández et al., 2015).

Higher prevalence of human strongyloidosis was recorded when similar methodologies were employed such as the Kato-Katz technique by multiple examinations of the stool sample (Glinz et al., 2010) or when each stool sample from the same individual was plated onto ten agar plates (Buonfrate et al., 2017b).

The good performance of rt-PCR and the good specificity of IFAT with high IgG titres in the diagnosis of human infection were already recorded in a retrospective study on 223 human patients (Buonfrate et al., 2017b). Therefore, although faecal examination presents inherent limitations due to the collection of fresh feces, the combination of parasitological and molecular tests improves the diagnosis of dogs infected by *S. stercoralis*. The accuracy of serology, molecular and coprological tests for *S. stercoralis* is detected against a primary CRS (using faecal-based positivity) and a secondary CRS (which includes serological positivity). Through Baermann examination, the risk of any false positive results was excluded considering both the morphological identification of larvae and their confirmatory sequencing. Nonetheless, the lower performance of Baermann than rt-PCR suggests that a single stool examination by Baermann may fail to detect *S. stercoralis* larvae in infected hosts, also due to the low viable worm burden. Conversely, rt-PCR may detect also unviable larvae, when present.

Even considering the IFAT limitations for the diagnosis of strongyloidosis in dogs (i.e. difficulty in setting up the test, in result interpretation and lack of validation in dogs), the test was the most sensitive according to the CRS2 analysis (Table 1), as demonstrated for the diagnosis in humans (Requena-Méndez et al., 2013; Bisoffi et al., 2014; Buonfrate et al., 2017b). Although the usefulness of IFAT for both diagnosis and prevalence studies has been scantily investigated in dogs (Ferreira-Júnior et al., 2006; Gonçalves et al., 2007), a higher prevalence of infected animals was recorded by serology than by coprology. In spite of the low specificity of the IFAT (i.e. up to 60% in CRS2), this technique could be useful for screening animal populations also considering the chronic status of the disease and its lethality in immunocompromised individuals. The diagnostic performance of IFAT provided by ROC analysis indicated that the specificity increased for higher titers ($\geq 1:320$), which could be used for a certain diagnosis of strongyloidosis without the support of any faecal-based tests. Data confirming that the specificity of IFAT increases for high titres has been reported also in humans (Bisoffi et al., 2014; Buonfrate et al., 2017b).

The study on the 4-week follow-up on dogs positive to *S. stercoralis* at the parasitological examination (Table 2) indicated the inconsistent shedding of L1, suggesting the importance of multiple collections of feces for a reliable diagnosis, mostly if animals screened positive at the serology. The parasitological positivity of dogs at T0 overlaps the results of rt-PCR, except for six animals, which, scored positive to IFAT only with titres $\geq 1:80$ (Table 2).

The only two dogs scored positive to *S. stercoralis* at T0 and negative at 3 and/or 4 weeks follow-up at both Baermann and rt-PCR may depend only on the sensitivity of the parasitological tests. Of the two dogs treated with ivermectin soon after the strongyloidosis diagnosis, one dog died despite the treatment, whereas the other dog discontinued to shed L1 in the feces during the follow-up period as detected by Baermann and rt-PCR, suggesting the usefulness of both tests in monitoring the treatment efficacy (Mansfield and Schad, 1992; Yang et al., 2013).

The gastrointestinal worms remain an important and common finding in shelter dogs, including those of zoonotic concerns (Martínez-Carrasco et al., 2007; Martins et al., 2012; Neves et al., 2014; Schär et al., 2014). The overall prevalence of intestinal helminths (71.2%) reflects the living conditions in a kennel where

overcrowding and environmental contamination favour parasite transmission and maintenance of infestations (Otranto *et al.*, 2017). In addition, the high prevalence of *S. stercoralis* along with *T. canis* (49.1%) and Ancylostomatidae (3.4%) is of concern as it represents a potential hazard for shelter workers. Therefore, more effective treatment strategies and improvement in measures for the prevention and control of these infections are required. The detection of *Trichostrongylus axei* 'feline genotype' in dogs is unexpected (Šlapeta *et al.*, 2012; Gookin *et al.*, 2017). The single case of *T. foetus* in a shelter dog microscopically and molecularly identified is of relevance because the epidemiology of feline trichostrongylosis and the spectrum of reservoir hosts is not known.

In conclusion, the use of rt-PCR and Baermann tests is an optimal approach to detect *S. stercoralis* patent infection, and therefore the reservoir dogs, although intermittent larval shedding may result in a false negative result. Therefore, IFAT assay, highly sensitive for screening and specific for diagnosis with IgG titres $\geq 1:320$, should be used in combination with parasitological exams for diagnosis of strongyloidiasis. Under the above circumstances and considering the tight human-dog bounds, an improvement in the control and prevention of parasite infections is mandatory. The finding of an effective therapy in dogs, the monitoring of larval shedding and antibodies titres in infected animals after treatment, would deserve further investigations.

Acknowledgements. We are grateful to Dr Vito Colella (University of Bari) for his suggestions and comments to the manuscript and to the shelter's workers for their invaluable support.

Financial support. This research received no specific grant from any funding agency, commercial or not-for-profit sectors.

Conflict of interest. None.

Ethical standards. The protocol of this study was approved by the Ethical Committee of the Department of Veterinary Medicine of the University of Bari, Italy (Prot. Uniba 6/17).

References

- Anselmi M, Buonfrate D, Guevara Espinoza A, Prandi R, Marquez M, Gobbo M, Montresor A, Albonico M, Racines Orbe M, Martin Moreira J and Bisoffi Z (2015) Mass administration of ivermectin for the elimination of onchocerciasis significantly reduced and maintained low the prevalence of *Strongyloides stercoralis* in Esmeraldas, Ecuador. *PLoS Neglected Tropical Diseases* **9**, e0004150.
- Bisoffi Z, Buonfrate D, Angheben A, Boscolo M, Anselmi M, Marocco S, Monteiro G, Gobbo M, Bisoffi G and Gobbi F (2011) Randomized clinical trial on ivermectin versus thiabendazole for the treatment of strongyloidiasis. *PLoS Neglected Tropical Diseases* **5**, e1254.
- Bisoffi Z, Buonfrate D, Montresor A, Requena-Mendez A, Munoz J, Krolewiecki AJ, Gotuzzo E, Mena MA, Chiodini PL, Anselmi M, Moreira J and Albonico M (2013) *Strongyloides stercoralis*: a plea for action. *PLoS Neglected Tropical Diseases* **7**, e2214.
- Bisoffi Z, Buonfrate D, Sequi M, Mejia R, Cimino RO, Krolewiecki AJ, Albonico M, Gobbo M, Bonafini S, Angheben A, Requena-Mendez A, Muñoz J and Nutman TB (2014) Diagnostic accuracy of five serologic tests for *Strongyloides stercoralis* infection. *PLoS Neglected Tropical Diseases* **8**, e2640.
- Boscolo M, Gobbo M, Mantovani W, Degani M, Anselmi M, Monteiro GB, Marocco S, Angheben A, Mistretta M, Santacatterina M, Tais S and Bisoffi Z (2007) Evaluation of an indirect immunofluorescence assay for strongyloidiasis as a tool for diagnosis and follow-up. *Clinical and Vaccine Immunology* **14**, 129–133.
- Buonfrate D, Formenti F, Perandin F and Bisoffi Z (2015) Novel approaches to the diagnosis of *Strongyloides stercoralis* infection. *Clinical Microbiology and Infection* **21**, 543–552.
- Buonfrate D, Baldissera M, Abrescia F, Bassetti M, Caramaschi G, Giobbia M, Mascarello M, Rodari P, Scattolo N, Napoletano G and Bisoffi Z and CCM *Strongyloides* Study Group (2016) Epidemiology of *Strongyloides stercoralis* in northern Italy: results of a multicentre case-control study, February 2013 to July 2014. *Euro Surveillance* **21**, pii=30310. doi: 10.2807/1560-7917.ES.2016.21.31.30310.
- Buonfrate D, Paradies P, Iarussi F, Formenti F, Perandin F, Otranto D and Bisoffi Z (2017a) Serological and molecular tests for the diagnosis of *Strongyloides stercoralis* infection in dogs. *Parasitology Research* **116**, 2027–2029.
- Buonfrate D, Perandin F, Formenti F and Bisoffi Z (2017b) A retrospective study comparing agar plate culture, indirect immunofluorescence and real-time PCR for the diagnosis of *Strongyloides stercoralis* infection. *Parasitology* **144**, 812–816.
- Buonfrate D, Requena-Mendez A, Angheben A, Cinquini M, Cruciani M, Fittipaldo A, Giorli G, Gobbi F, Piubelli C and Bisoffi Z (2018) Accuracy of molecular biology techniques for the diagnosis of *Strongyloides stercoralis* infection – A systematic review and meta-analysis. *PLoS Neglected Tropical Diseases* **12**, e0006229.
- Cabezas-Fernández MT, Salas-Coronas J, Lozano-Serrano AB, Vazquez-Villegas J, Cabeza-Barrera MI and Cobo F (2015) Strongyloidiasis in immigrants in Southern Spain. *Enfermedades Infecciosas y Microbiología Clínica* **33**, 37–39.
- Cervone M, Giannelli A, Otranto D and Perrucci S (2016) *Strongyloides stercoralis* hyperinfection in an immunosuppressed dog from France. *Revue Vétérinaire Clinique* **51**, 55–59.
- Cohen J (1960) A coefficient of agreement for nominal scale. *Educational and Psychological Measurement* **20**, 37–46.
- Dillard K, Saari SAM and Anttila M (2007) *Strongyloides stercoralis* infection in a Finnish kennel. *Acta Veterinaria Scandinavica* **49**, 37.
- Epe C, Ising-Volmer S and Stoye M (1993) Parasitological fecal studies of equids, dogs, cats, and hedgehogs during the years 1984–1991. *Deutsche Tierärztliche Wochenschrift* **100**, 426–428.
- Ferreira-Júnior A, Goncalves-Pires MRF, Silva DAO, Goncalves ALR and Costa-Cruz JM (2006) Parasitological and serological diagnosis of *Strongyloides stercoralis* in domesticated dogs from southeastern Brazil. *Veterinary Parasitology* **136**, 137–145.
- Gates MC and Nolan TJ (2009) Endoparasite prevalence and recurrence across different age groups of dogs and cats. *Veterinary Parasitology* **166**, 153–158.
- Glinz D, Silué KD, Knopp S, Lohourignon LK, Yao KP, Steinmann P, Rinaldi L, Cringoli G, N'Goran EK and Utzinger J (2010) Comparing diagnostic accuracy of Kato-Katz, Koga agar plate, ether-concentration, and FLOTAC for *Schistosoma mansoni* and soil-transmitted helminths. *PLoS Neglected Tropical Diseases* **4**, e754.
- Gonçalves AL, Machado GA, Gonçalves-Pires MR, Ferreira-Júnior A, Silva DA and Costa-Cruz JM (2007) Evaluation of strongyloidiasis in kennel dogs and keepers by parasitological and serological assays. *Veterinary Parasitology* **147**, 132–139.
- Gookin JL, Hanrahan K and Levy MG (2017) The conundrum of feline trichostrongylosis: the more we learn the 'trickier' it gets. *Journal of Feline Medicine and Surgery* **19**, 261–274.
- Hasegawa H, Sato H, Fujita S, Nguema PP, Nobusue K, Miyagi K, Kooriyama T, Takenoshita Y, Noda S, Sato A, Morimoto A, Ikeda Y and Nishida T (2010) Molecular identification of the causative agent of human strongyloidiasis acquired in Tanzania: dispersal and diversity of *Strongyloides* spp. and their hosts. *Parasitology International* **59**, 407–413.
- Jaleta TG, Zhou S, Bemm FM, Schär F, Khieu V, Muth S, Odermatt P, Lok JB and Streit A (2017) Different but overlapping populations of *Strongyloides stercoralis* in dogs and humans-Dogs as a possible source for zoonotic strongyloidiasis. *PLoS Neglected Tropical Diseases* **11**, e0005752.
- Koga K, Kasuya S, Khamboonruang C, Sukhavat K, Ieda M, Takatsuka N, Kita K and Ohtomo H (1991) A modified agar plate method for detection of *Strongyloides stercoralis*. *The American Journal of Tropical Medicine and Hygiene* **45**, 518–521.
- Little MD (1966) Comparative morphology of six species of *Strongyloides* (Nematoda) and redefinition of the Genus. *The Journal of Parasitology* **52**, 69–84.
- Mansfield L and Schad GA (1992) Ivermectin treatment of naturally acquired and experimentally induced infections in dogs. *Journal of the American Veterinary Medical Association* **201**, 726–730.
- Martínez-Carrasco C, Berriatua E, Garijo M, Martínez J, Alonso FD and de Ybáñez RR (2007) Epidemiological study of non-systemic parasitism in dogs in southeast Mediterranean Spain assessed by coprological and post-mortem examination. *Zoonoses and Public Health* **54**, 195–203.

- Martins CM, Barros Cda C, Bier D, Marinho AP, Figueiredo JM, Hoffmann JL, Molento MB and Biondo AW (2012) Dog parasite incidence and risk factors, from sampling after one-year interval, in Pinhais, Brazil. *Revista Brasileira de Parasitologia Veterinaria* **21**, 101–106.
- Neves D, Lobo L, Simões PB and Cardoso L (2014) Frequency of intestinal parasites in pet dogs from an urban area (Greater Oporto, northern Portugal). *Veterinary Parasitology* **200**, 295–298.
- Nutman TB (2017) Human infection with *Strongyloides stercoralis* and other related *Strongyloides* species. *Parasitology* **144**, 263–273.
- Otranto D, Dantas-Torres F, Mihalca AD, Traub RJ, Lappin M and Baneth G (2017) Zoonotic parasites of sheltered and stray dogs in the era of the global economic and political crisis. *Trends in Parasitology* **33**, 813–825.
- Papazahariadou M, Founta A, Papadopoulos E, Chliounakis S, Antoniadou-Sotiriadou K and Theodorides Y (2007) Gastrointestinal parasites of shepherd and hunting dogs in the Serres Prefecture, Northern Greece. *Veterinary Parasitology* **148**, 170–173.
- Paradies P, Iarussi F, Sasanelli M, Capogna A, Lia RP, Zucca D, Greco B, Cantacessi C and Otranto D (2017) Occurrence of strongyloidiasis in privately owned and sheltered dogs: clinical presentation and treatment outcome. *Parasites & Vectors* **10**, 345.
- R Core Team (2017) R: A language and environment for statistical computing. R Foundation for Statistical Computing, Vienna, Austria. Available at <https://www.R-project.org/>.
- Requena-Méndez A, Chiodini P, Bisoffi Z, Buonfrate D, Gotuzzo E and Muñoz J (2013) The laboratory diagnosis and follow up of strongyloidiasis: a systematic review. *PLoS Neglected Tropical Diseases* **7**, e2002.
- Riggio F, Mannella R, Ariti G and Perrucci S (2013) Intestinal and lung parasites in owned dogs and cats from central Italy. *Veterinary Parasitology* **193**, 78–84.
- Rutjes AW, Reitsma JB, Coomarasamy A, Khan KS and Bossuyt PM (2007) Evaluation of diagnostic tests when there is no gold standard. A review of methods. *Health Technology Assessment* **11**, iii, ix–51.
- Schär F, Trostorf U, Giardina F, Khieu V, Muth S, Marti H, Vounatsou P and Odermatt P (2013) *Strongyloides stercoralis*: global distribution and risk factors. *PLoS Neglected Tropical Diseases* **7**, e2288.
- Schär F, Inpankaew T, Traub RJ, Khieu V, Dalsgaard A, Chimnoi W, Chhoun C, Sok D, Marti H, Muth S and Odermatt P (2014) The prevalence and diversity of intestinal parasitic infections in humans and domestic animals in a rural Cambodian village. *Parasitology International* **63**, 597–603.
- Šlapeta J, Craig S, McDonnell D and Emery D (2010) *Tritrichomonas foetus* from domestic cats and cattle are genetically distinct. *Experimental Parasitology* **126**, 209–213.
- Šlapeta J, Müller N, Stack C, Walker G, Lew-Tabor A, Tachezy J and Frey CF (2012) Comparative analysis of *Tritrichomonas foetus* (Riedmüller, 1928) cat genotype, *T. foetus* (riedmüller, 1928) cattle genotype and *Tritrichomonas suis* (Davaine, 1875) at ten DNA loci. *International Journal for Parasitology* **42**, 1143–1149.
- Thamsborg SM, Ketzis J, Horii Y and Matthews JB (2017) *Strongyloides* spp. infections of veterinary importance. *Parasitology* **144**, 274–284.
- Verweij JJ, Canales M, Polman K, Ziem J, Brienen EA, Polderman AM and van Lieshout L (2009) Molecular diagnosis of *Strongyloides stercoralis* in faecal samples using real-time PCR. *Transactions of the Royal Society of Tropical Medicine and Hygiene* **103**, 342–346.
- Viney M (2017) *Strongyloides*. *Parasitology* **144**, 259–262.
- Yang M, Gebeyehu EB, Jung SJ, Kwon OD and Kwak D (2013) Treatment of naturally acquired *Strongyloides stercoralis* infection in a dog with ivermectin. *Journal of Animal and Plant Sciences* **23**, 337–339.