Endoscopic Caldwell-Luc technique

L MASTERSON, W AL GARGAZ, A P BATH

Abstract

This report describes a combined approach to the maxillary sinus, used to deal with mucosal pathology. The technique uses a powered microdebrider with angled endoscopes and is minimally invasive. It is cost-effective and offers the potential for decreased surgical time, reduced post-operative healing time and reduced post-operative morbidity.

Key words: Maxillary Sinus; Endoscopy; Otorhinolaryngologic Surgical Procedures; Caldwell-Luc

Introduction

Endoscopic nasal surgery has gained wide acceptance as a safe treatment modality for chronic sinus disease.^{1,2} It enables a minimally invasive approach, reducing patient morbidity. New instruments for endoscopic nasal surgery continue to be introduced in an attempt to reduce the problems associated with 'grabbing' tools, which essentially tear tissue and strip mucosa. However, accessing areas that can only be visualised with 30° and 70° endoscopes remains one of the most difficult challenges in this field.³ Such access limitations can cause difficulties when dealing with pathology on the lateral and anterior maxillary sinus walls, such as the base of an antrochoanal polyp or a transitional cell papilloma.

An endoscopic Caldwell–Luc technique has been utilised by the senior author for many years and is minimally invasive.^{4,5} It offers a potential advantage over traditional approaches, and has not previously been described in the UK literature.⁶

Surgical technique

Appropriate pre-operative vasoconstriction of the nose is performed with the patient under general anaesthetic. Pathology within the nasal cavity is first addressed. If this extends into the maxillary sinus, as may occur with an antrochoanal polyp or transitional cell papilloma, an uncinectomy combined with a middle meatal antrostomy is performed to allow visualisation of the sinus.

Local anaesthetic with adrenaline is then infiltrated beneath the upper lip, over the site of the canine fossa. A 5 mm trocar with sheath is then inserted into the maxillary sinus via the canine fossa, parallel to the nasal floor, with a finger extended along its shaft to prevent deep penetration through the posterior wall (Figure 1). The trocar is removed, leaving the sheath in place, which is gently rotated to widen the bony hole. The maxillary sinus can be inspected using a 4 mm, 0° endoscope introduced through the sheath. The sheath is then removed and a microdebrider inserted with its suction tip closed. The assistant temporarily supports the microdebrider with its tip in the maxillary sinus whilst the surgeon re-inserts a 30° or 70° telescope into the nose (Figure 2). This allows a view, through the middle meatal antrostomy, of the tip of the instrument in the maxillary sinus (Figure 3). The surgeon can now deal with pathology in the maxillary sinus. In order to access more awkward areas, such as the

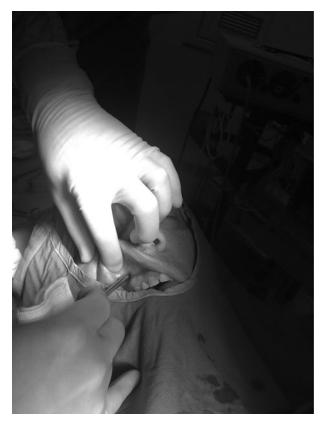

FIG. 1 Operative photograph showing trocar introduced through canine fossa.

From the ENT Department, Norfolk and Norwich University Hospital NHS Trust, UK. Accepted for publication: 16 October 2009. First published online 6 January 2010.

664

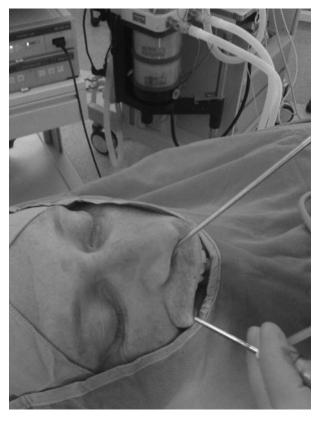

Fig. 2

Operative photograph showing combined approach technique, with the endoscope inserted through the right nostril and the powered microdebrider inserted through the canine fossa into the right maxillary sinus.

anterior wall, it is important to ensure that the microdebrider is not gripped by the bony hole formed by the trocar. If it is, the trocar and sheath should be re-introduced so that the sheath can be rotated to further enlarge the bony hole. This allows sufficient movement for the suction tip of the microdebrider to be rotated and placed directly over the area of pathology to be removed.

One area of potential concern with this technique is injury to the infra-orbital nerve. Extra care must be taken when using instrumentation on the superior wall of the sinus, as the nerve is not always protected within a bony canal. We would suggest that mucosa in this area is removed with caution, and that the microdebrider should be 'pulsed' to prevent suction of the nerve into the lumen.

Over the last two years, this technique has been used successfully in 10 patients under the care of the senior author. Five of these patients underwent surgery for removal of an antrochoanal polyp, three had transitional cell papilloma, and the remaining two had dental or unilateral chronic sinus pathology. The average time taken to perform the procedure was 38 minutes (range, 19–55 minutes). Seven of the 10 procedures were performed as day cases. No patients experienced major complications, such as infra-orbital nerve injury or oro-antral fistula. The post-operative appearance of the antral wall at six to eight weeks revealed healthy mucosa in all patients. One patient with transitional cell papilloma required surgery for recurrence after six months.

Discussion

This endoscopic Caldwell-Luc technique offers a simple, effective means of dealing with pathology in inaccessible

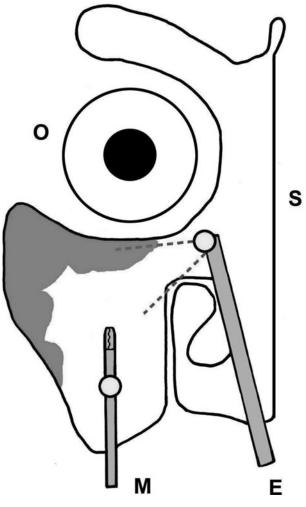

Fig. 3

Diagram showing removal of antral pathology with a 70° endoscope, viewed through the middle meatal antrostomy. O = right orbit; S = septum; M = microdebrider; E = endoscope

areas of the maxillary sinus when approached from the nasal cavity. The 5 mm trocar and sheath are inexpensive and are often included in endoscopic sinus instrument sets. The additional cost of extra equipment is therefore negligible. The operative time for this procedure would appear to be no longer, and perhaps shorter, than that for an 'open' procedure for removing pathology from the maxillary sinus.

Formal Caldwell–Luc procedures are widely acknowledged to be associated with a high incidence of post-operative complaints (i.e. pain, facial numbness, localised swelling and bleeding).^{7,8} However, the endoscopic Caldwell–Luc technique described above offers several benefits to the patient, including surgery as a day case, lower post-operative morbidity and reduced recurrence of disease.

References

- 1 Stammberger H. Endoscopic endonasal surgery concepts in treatment of recurring rhinosinusitis. Part II: surgical technique. *Otolaryngol Head Neck Surg* 1986;**94**: 147–56
- 2 Kennedy DW. Functional endoscopic sinus surgery. Arch Otolaryngol Head Neck Surg 1985;111:643-9
- 3 Orsel S, Sauvage JP, Puyraud S, Bessede JP. An original aspirator spoon for accessing maxillary sinus recesses. *ORL J Otorhinolaryngol Relat Spec* 2005;**86**:29–33

ENDOSCOPIC CALDWELL-LUC TECHNIQUE

- 4 Yanagisawa K, Coelho DH, Yanagisawa E. Endoscopic removal of the antral and choanal portions of an antrochoanal polyp. Ear Nose Throat J 2005;84:194-5
- 5 Endoscopic Mini Caldwell Luc procedure. In: http://www. youtube.com/watch?v=o6XVawv3ZEE [29 May 2009]
 6 Anselmo-Lima W, Demarco R, Asato M, Prado V. FESS
- and Caldwell-Luc as treatment for antrochonal polyps. Oto*laryngol Head Neck Surg* 2006;**135**(suppl 2):174 7 Lund V, Rowe-Jones J. The nose and paranasal sinuses. In:
- Gleeson M, ed. Scott-Brown's Otolaryngology, Head and Neck Surgery, 7th edn. London: Edward Arnold, 2008;1493–4
 Bolger W, Kennedy DW. Surgical complications and post-operative care. In: Kennedy DW, ed. Diseases of the Simulation of the Simulatio
- Sinuses: Diagnosis and Management, 1st edn. Michigan: BC Decker, 2001;315–16

Address for correspondence: Mr Liam Masterson, Department of ENT, Norfolk and Norwich University Hospital NHS Trust, Colney Lane, Norwich NR4 7UZ, UK.

Fax: 01603 287211 E-mail: lmm398@doctors.org.uk

Mr L Masterson takes responsibility for the integrity of the content of the paper. Competing interests: None declared